HEPATİT C OLGUSU HİSTOPATOLOJİ



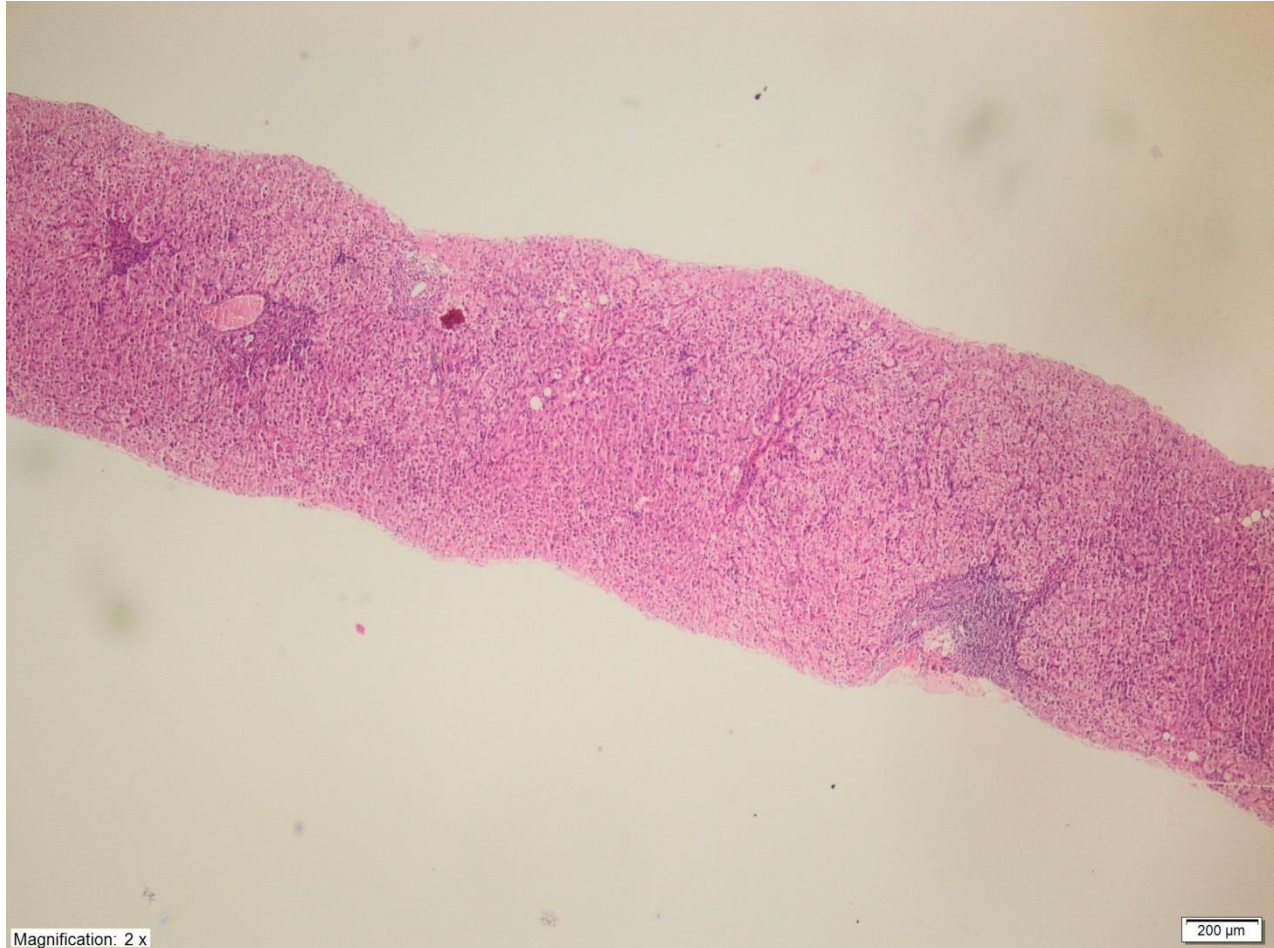

KARACIĞER PORTAL ALANLAR VE PARANKİM GENEL GÖRÜNÜM



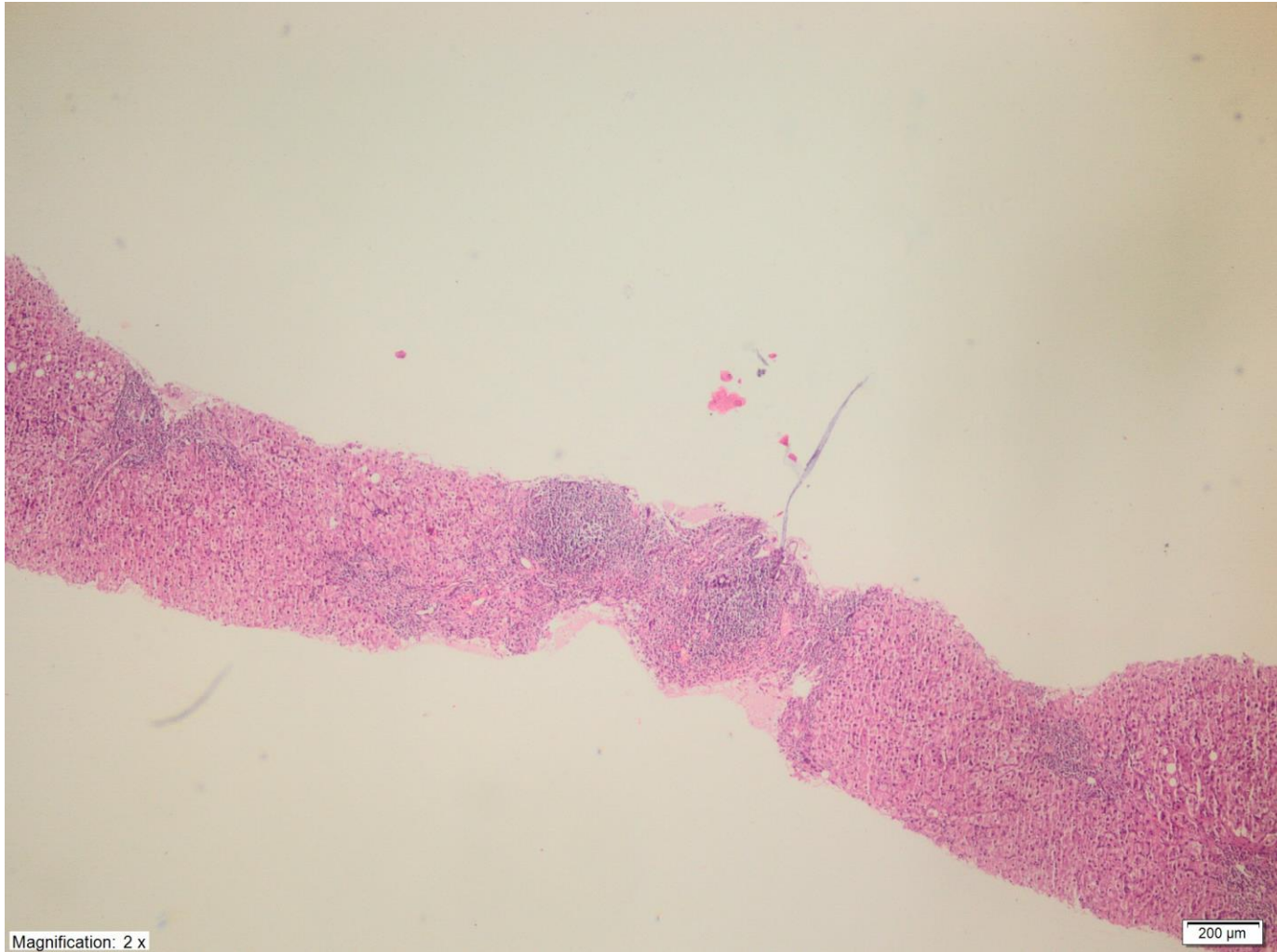

İTERFACE HEPATİTİ, PORTAL ALANLARIN %50 DEN FAZLASINDA DEVAM EDEN INFLAMASYON SKOR-4



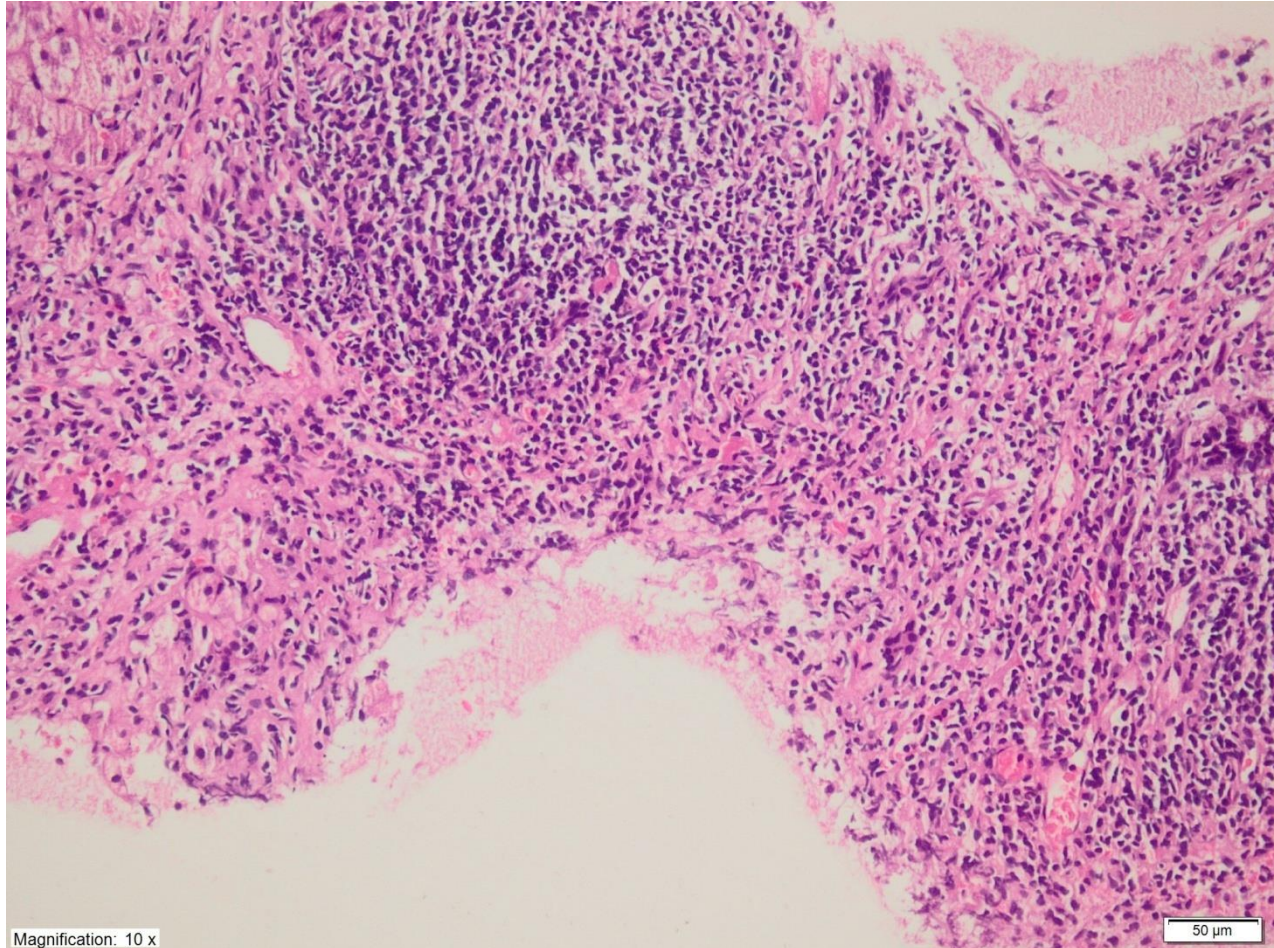

FOKAL LITİK NEKROZ, APOPİTOZ VE FOKAL YANGI X10 BÜYÜTMEDE 5-10 ODAKTA INFLAMASYON- SKOR-3



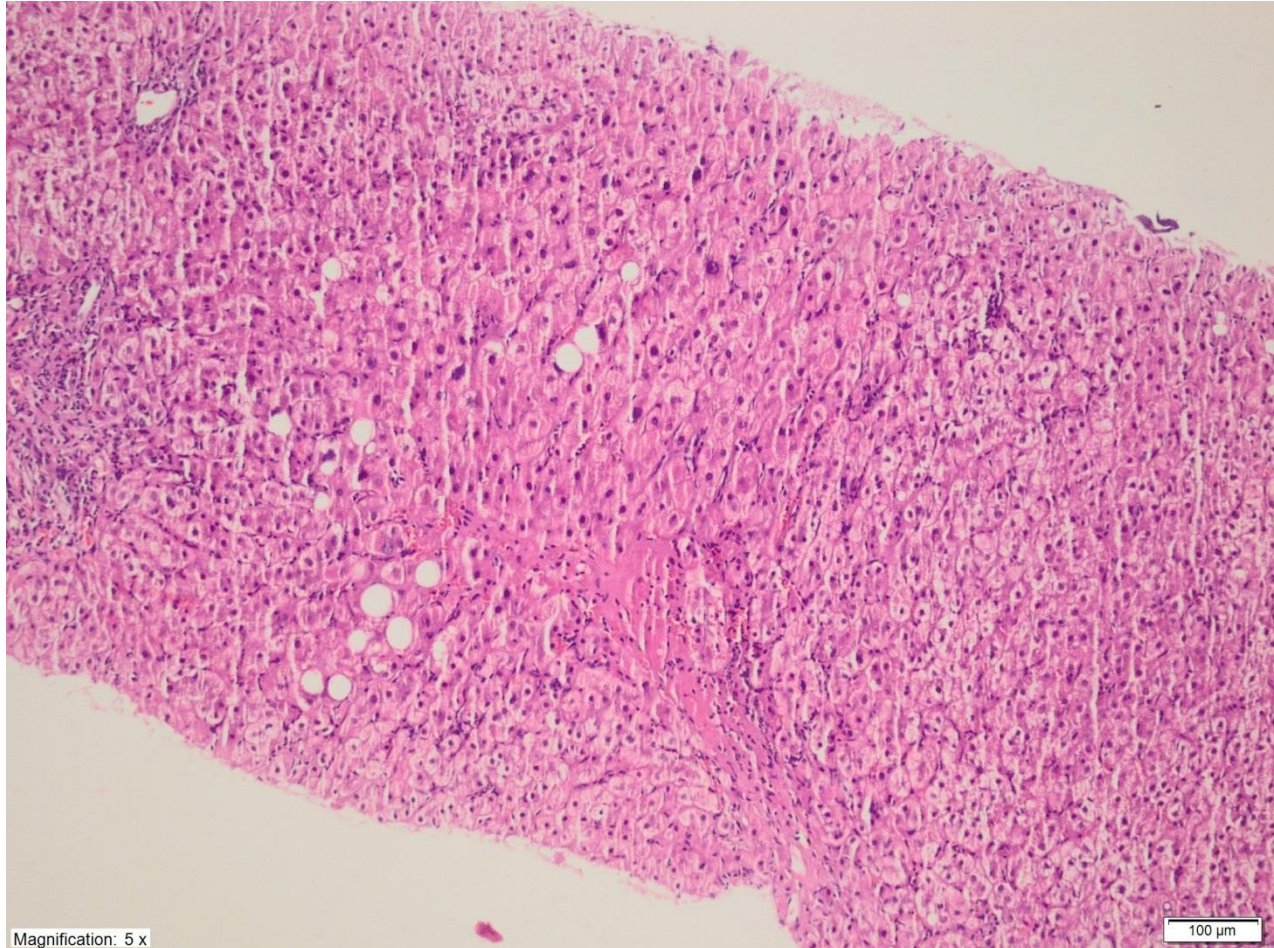

KONFLUENT NEKROZ RETİKÜLİN BOYASI, SKOR-0



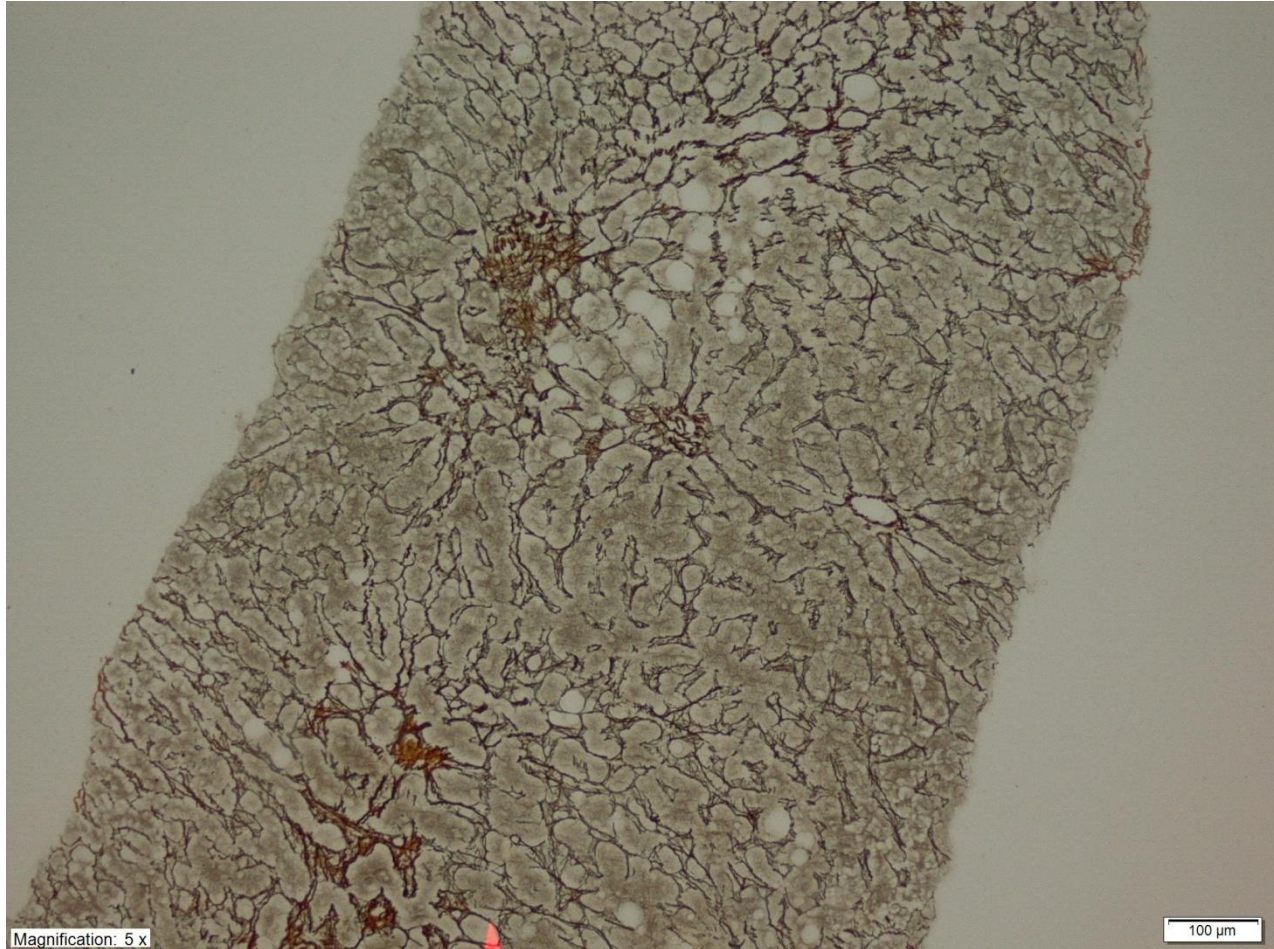

PORTAL INFLMASYON,TÜM PORTAL ALANLARDA BELIRGIN INFLAMASYON-SKOR-4



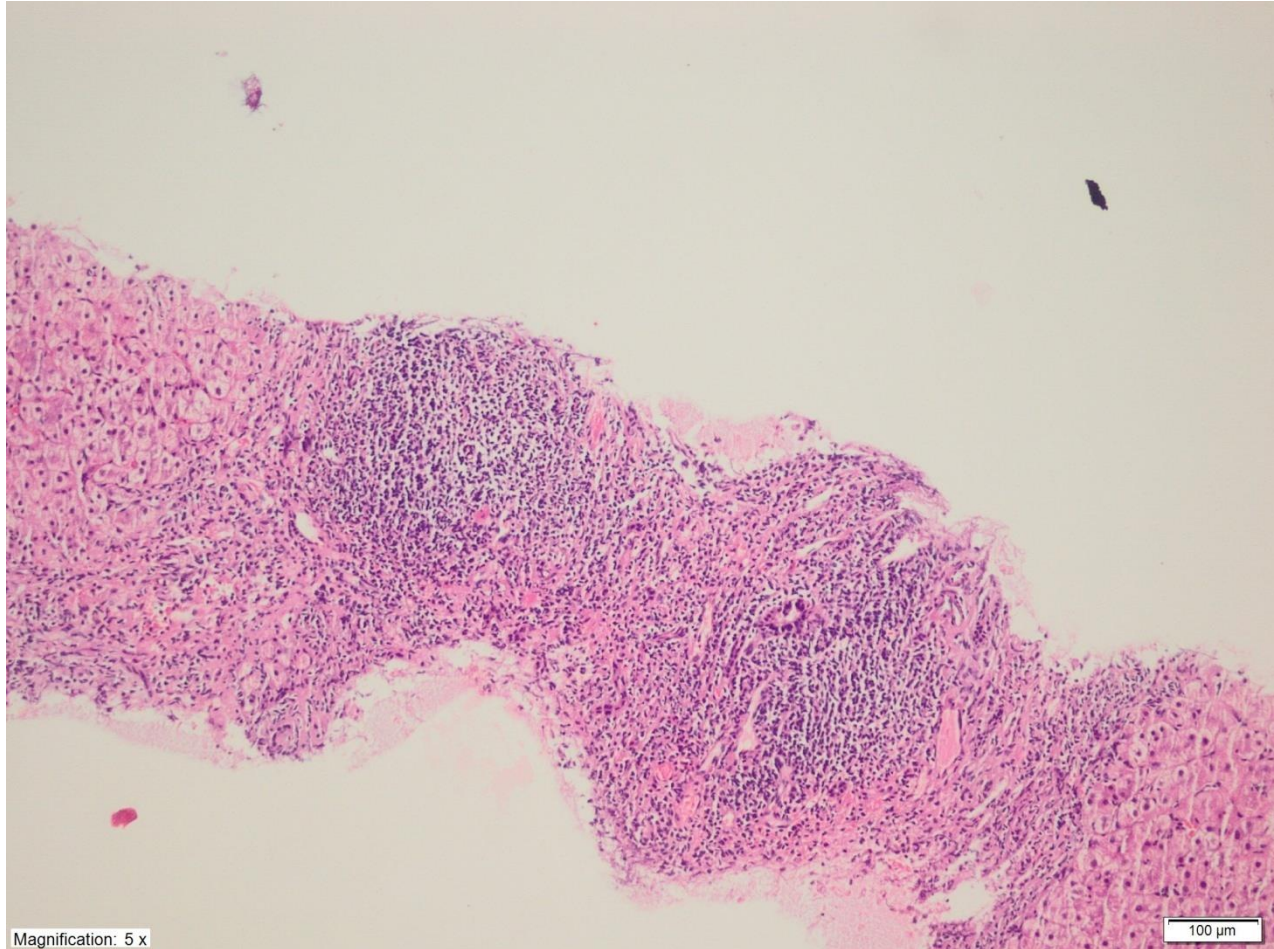

FIBROZIS ÇOĞU PORTAL ALANDA FIBRÖZ GENİŞLEME NADIR PORTOPORTAL KÖPRÜLEŞME-SKOR-3



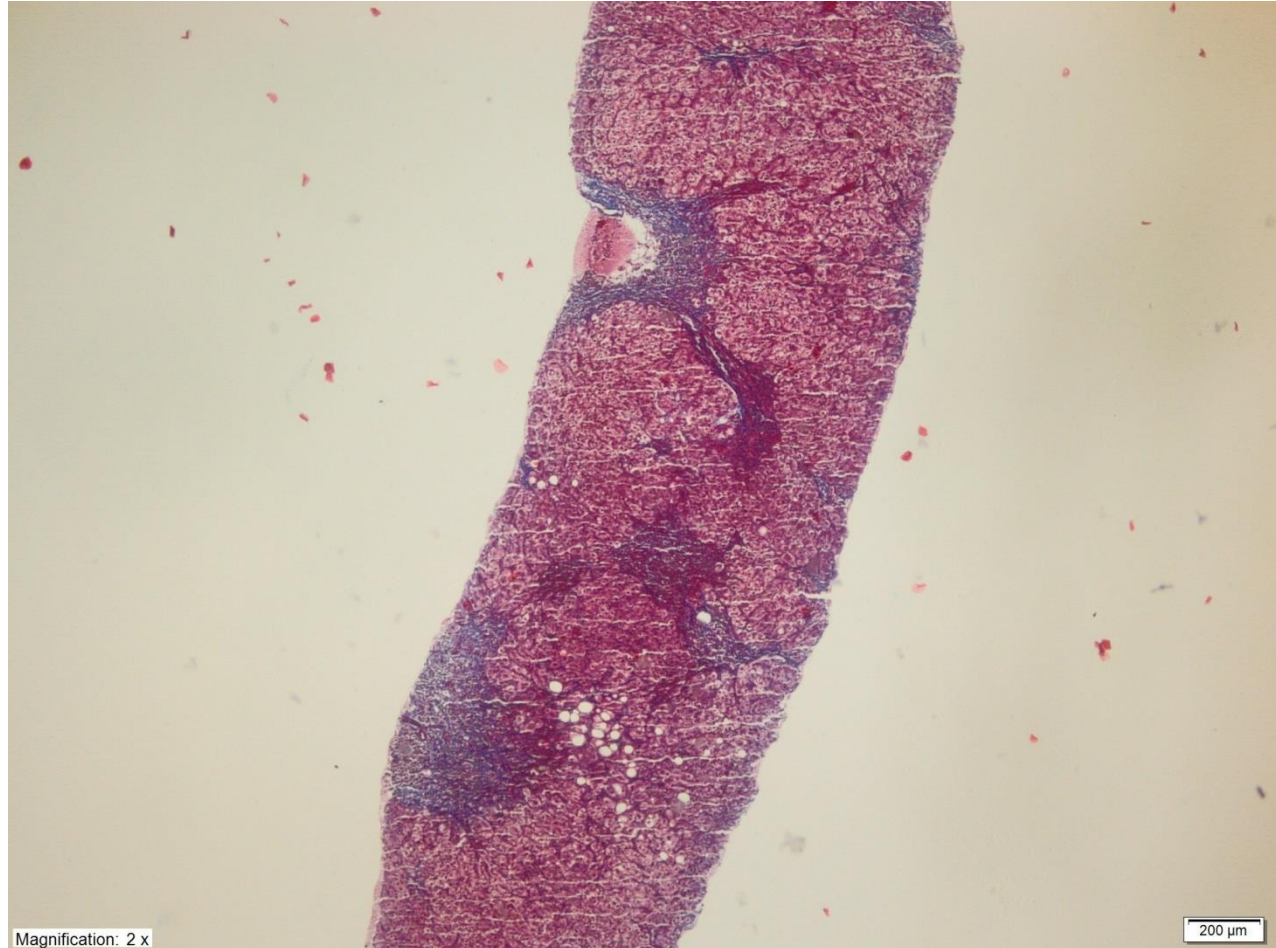

KRONİK AKTİF HEPATİT

- Modifiye histoloji aktivite indeksi 11/18
- Fibrozis 3/6

