KRONİK HEPATİT B OLGUSU



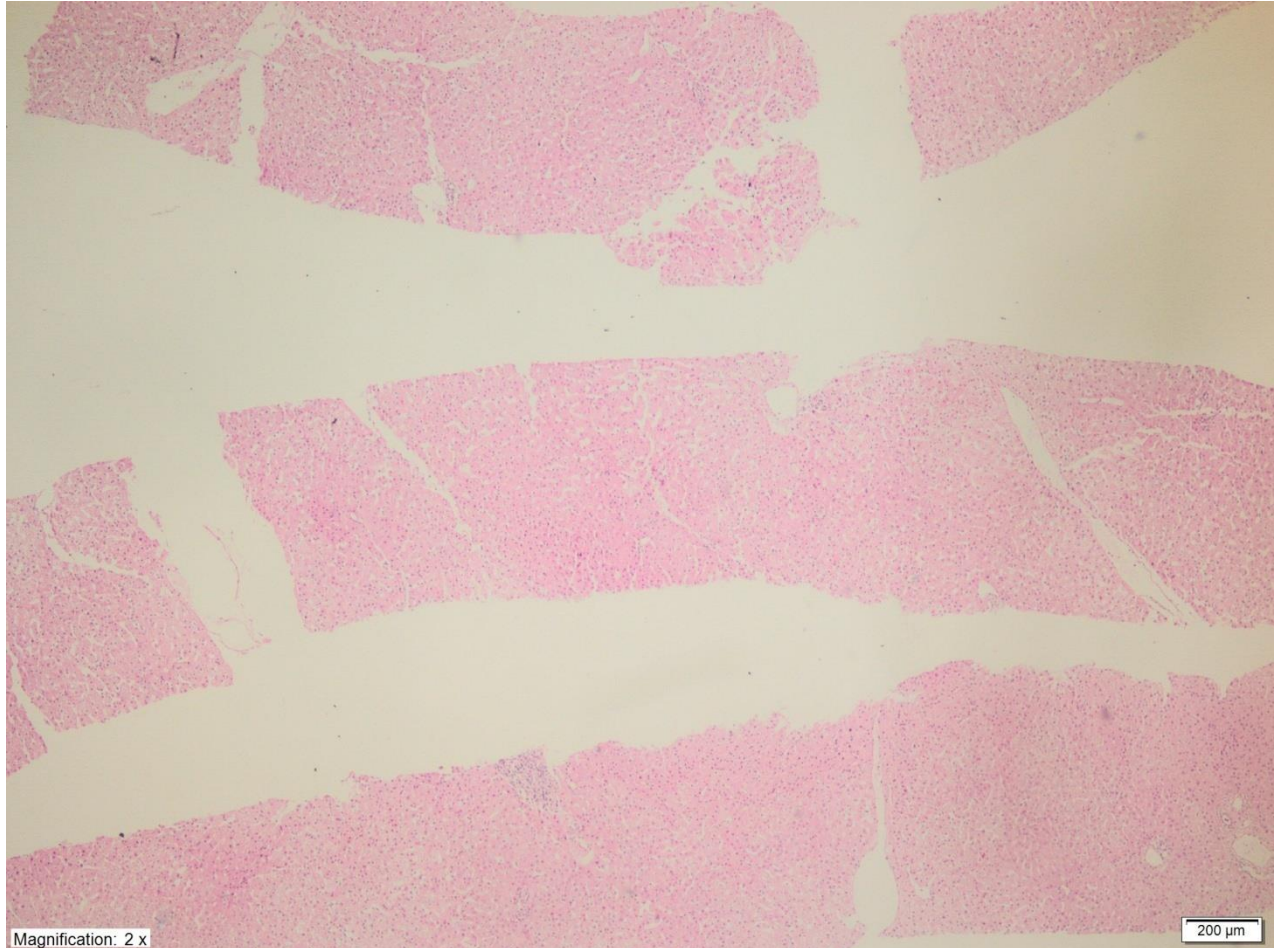

GENEL HISTOPATOLOJİK GÖRÜNÜM X40



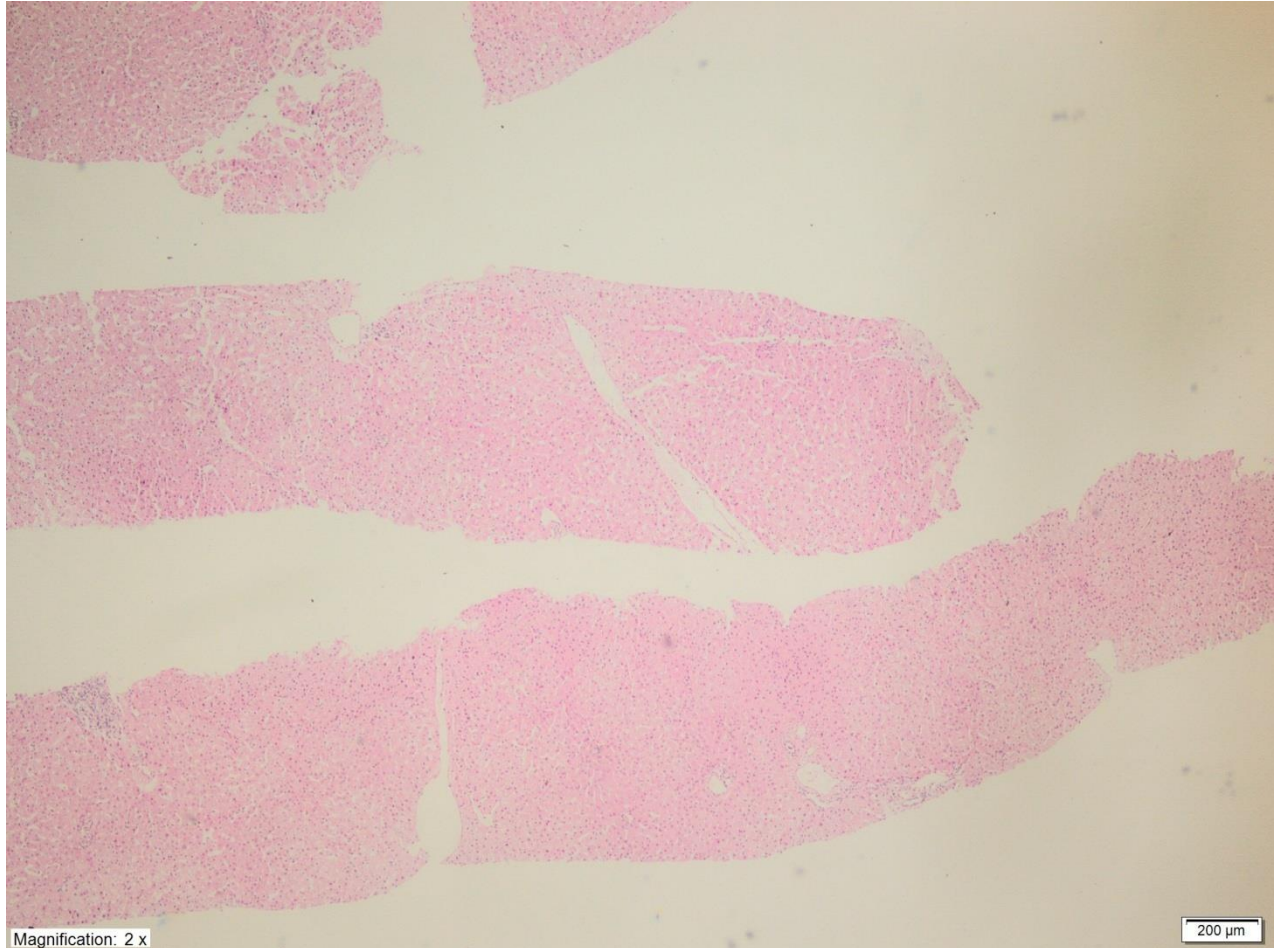

PERIportal, PERISEPTAL INTERFACE HEPATİTİ-SKOR-2
HAFIF-ORTA DERECEDE FOKAL ÇOĞU PORTAL ALANDA
PERIportal VEYA PERISEPTAL GÜVE YENİĞİ NEKROZU



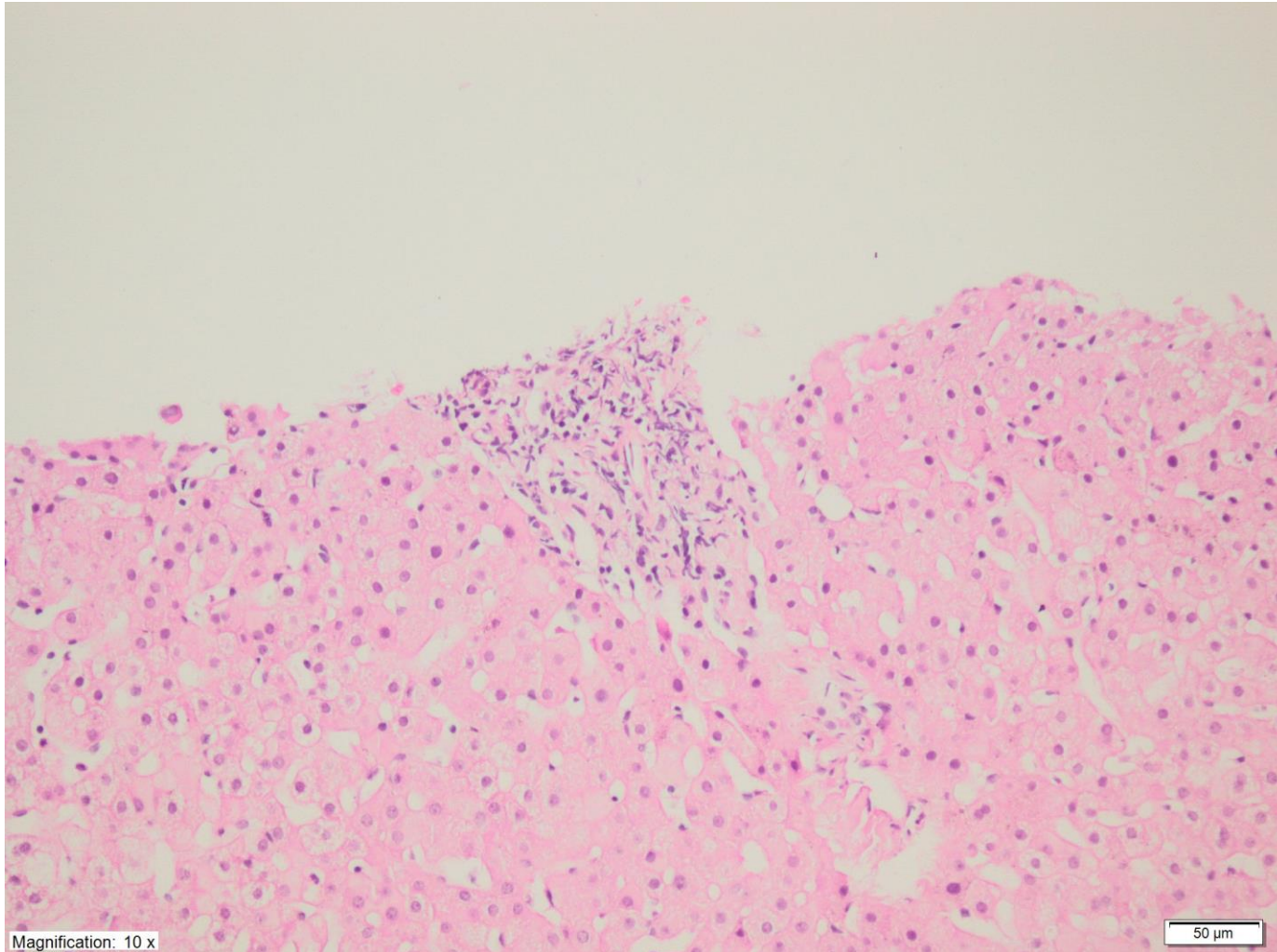

**PERIportal, PERISEPTAL INTERFACE HEPATİTİ-SKOR-2
HAFİF-ORTA DERECEDE FOKAL ÇOĞU PORTAL ALANDA
PERIportal VEYA PERISEPTAL GÜVE YENİĞİ NEKROZU**



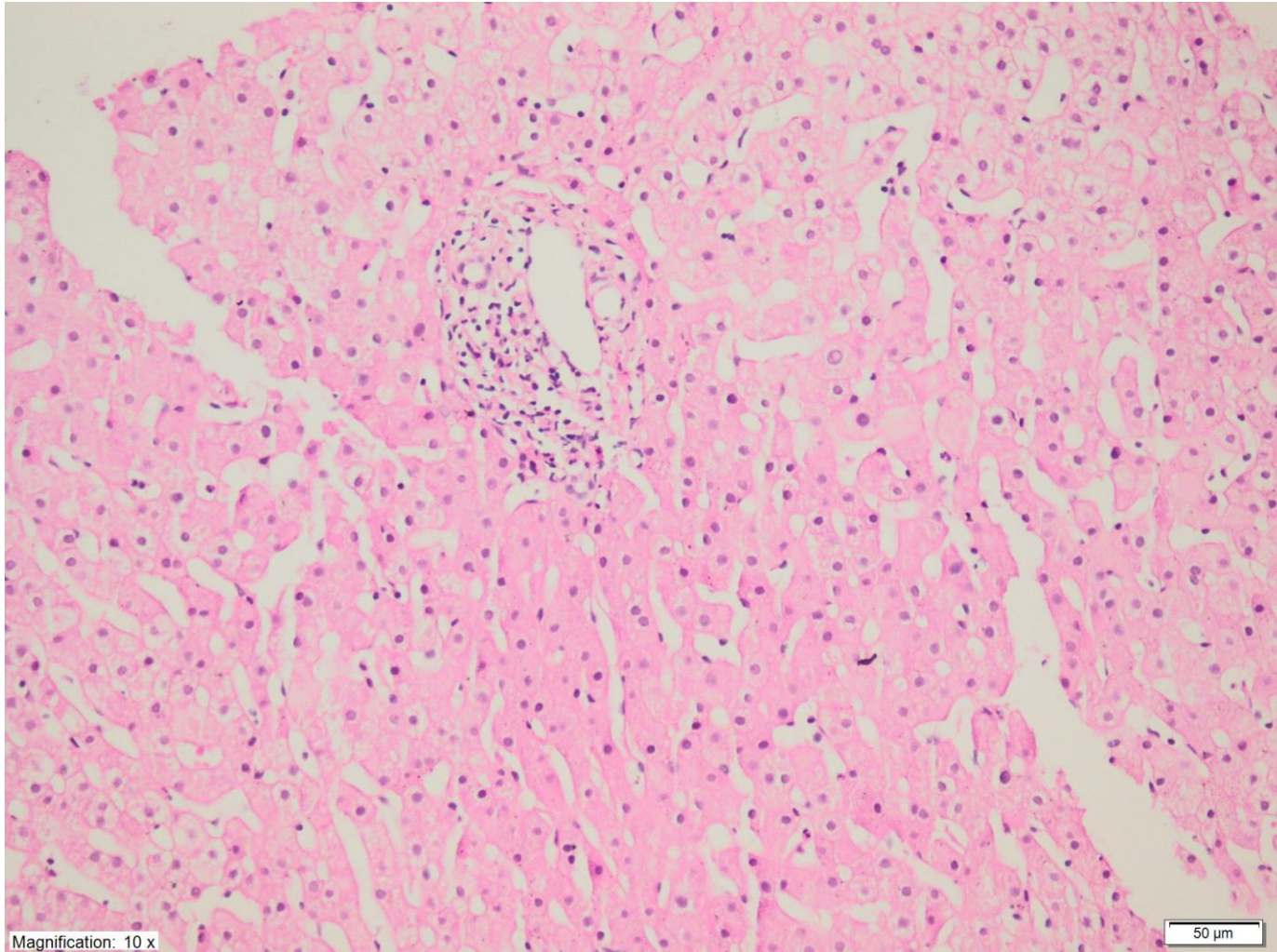

FOKAL LITİK NEKROZ, APOPTOZIS VE FOKAL YANGI-SKOR-1 10X BÜYÜTME ALANINDA BİR ALAN FOKAL LITİK NEKROZ APOPTOZ VE INFLAMASYON

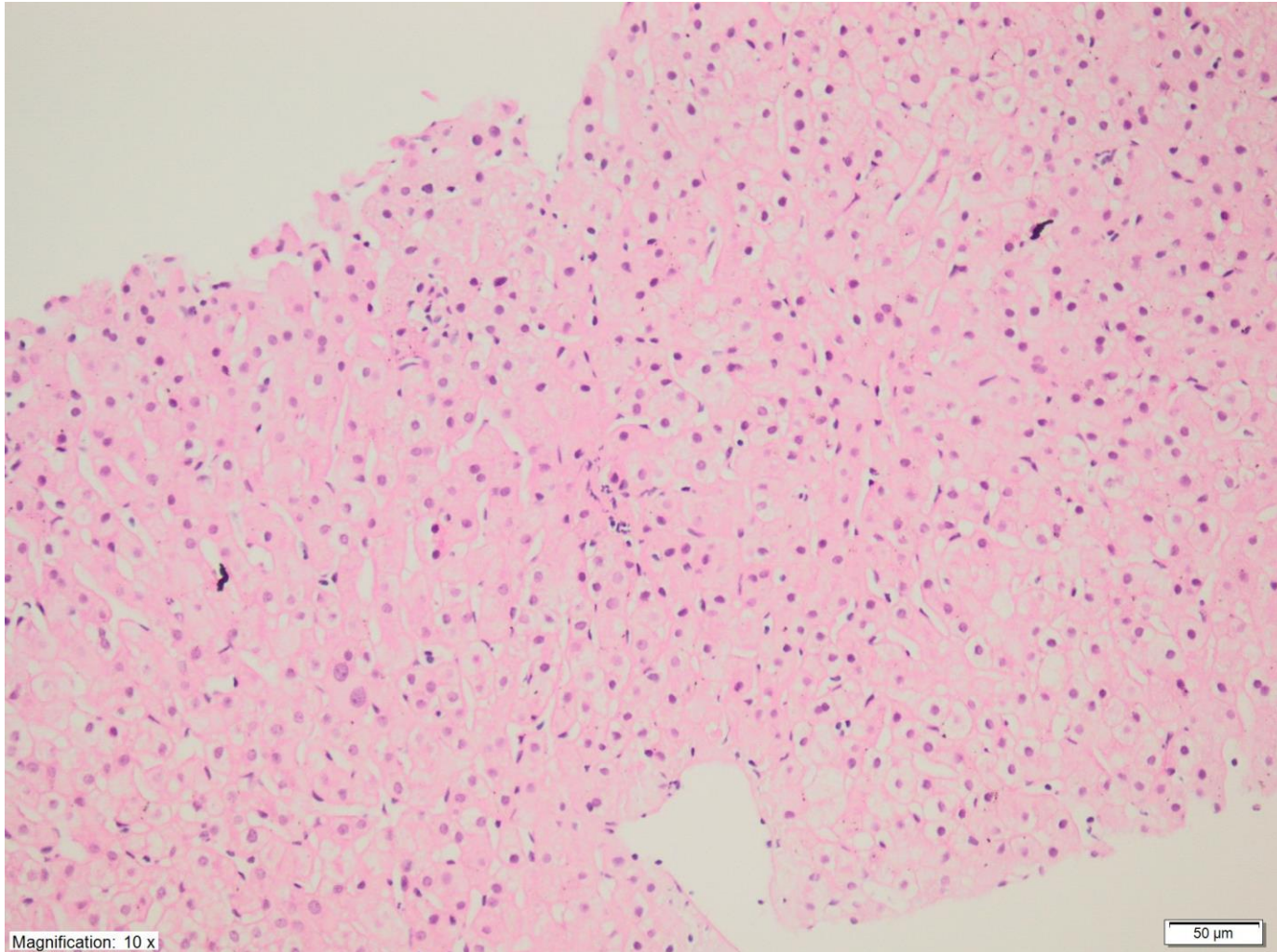

KONFLUENT NEKROZ SKOR-0



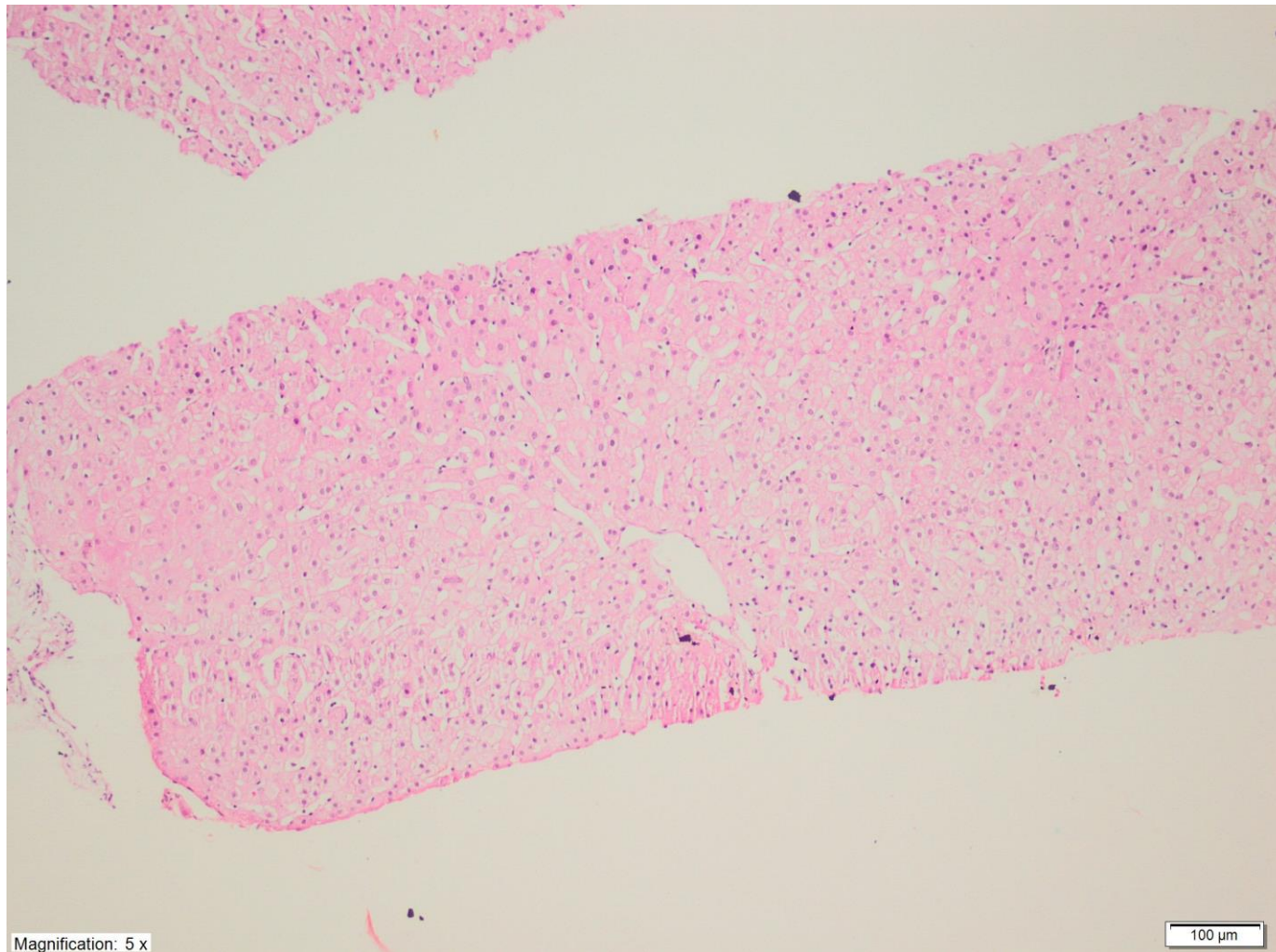

PORTAL INFLAMASYON-SKOR-2

BAZI VEYA PORTAL ALANLARDA ORTA DERECEDE INFLAMASYON



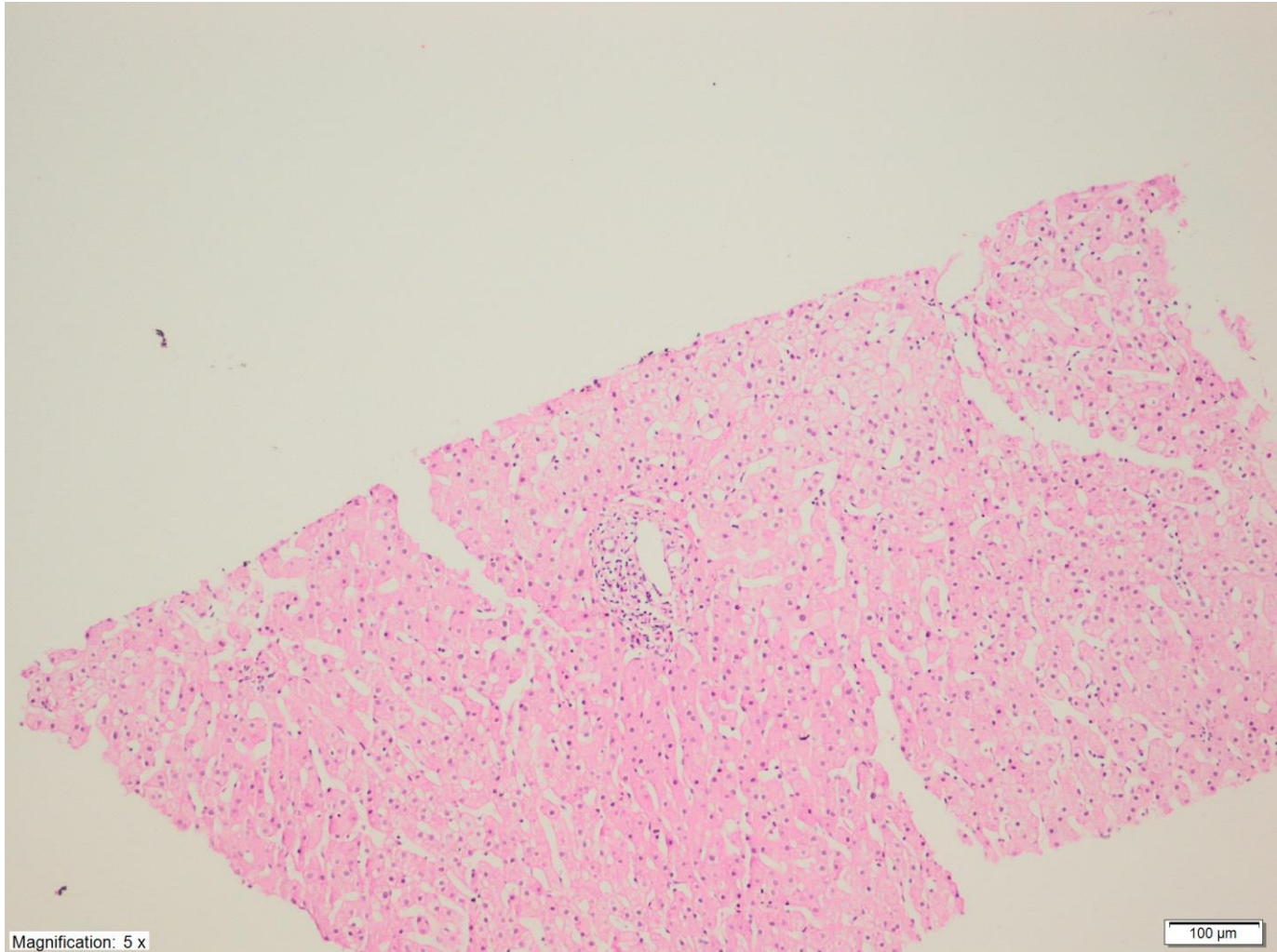

FIBROZIS-SKOR-1

BAZI PORTAL ALANLARDA FIBROZ UZANTILAR

