

Olgu Patolojisi

454-12 ; 478-15 (ERU)

Dr Kemal Deniz

Erciyes Üniversitesi Tıp Fakültesi

Patoloji Anabilim Dalı

454-12 (ERU)

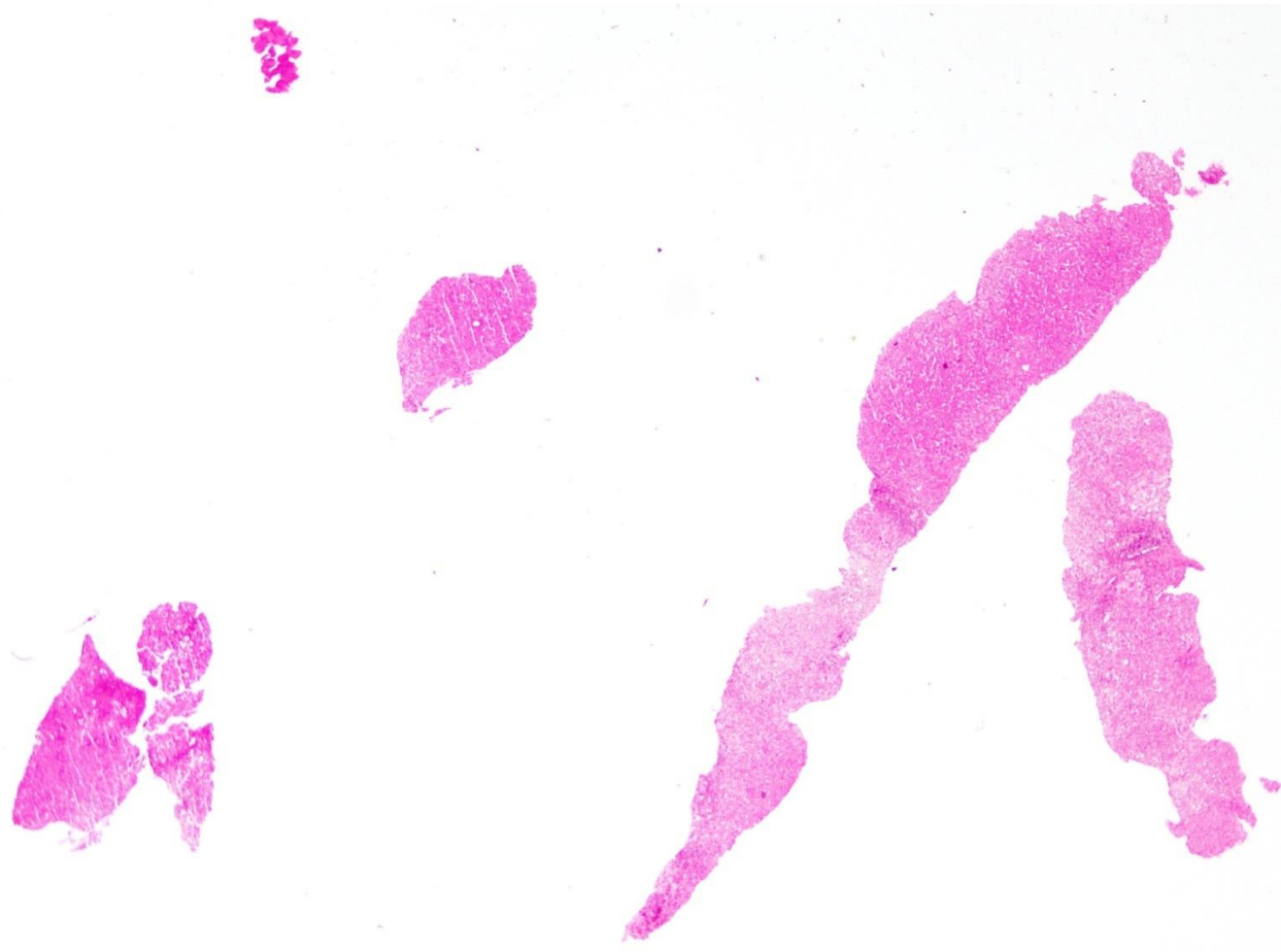

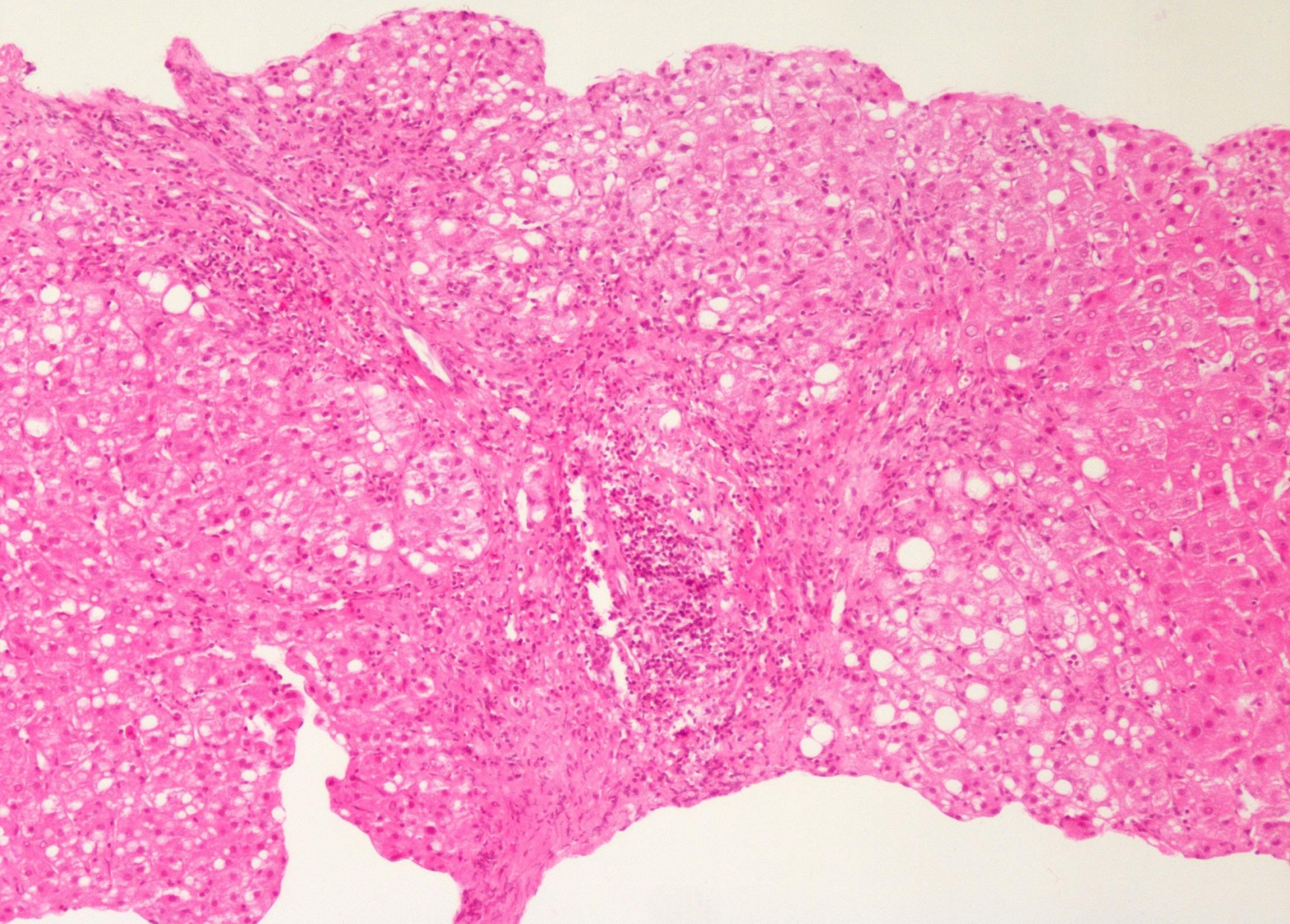

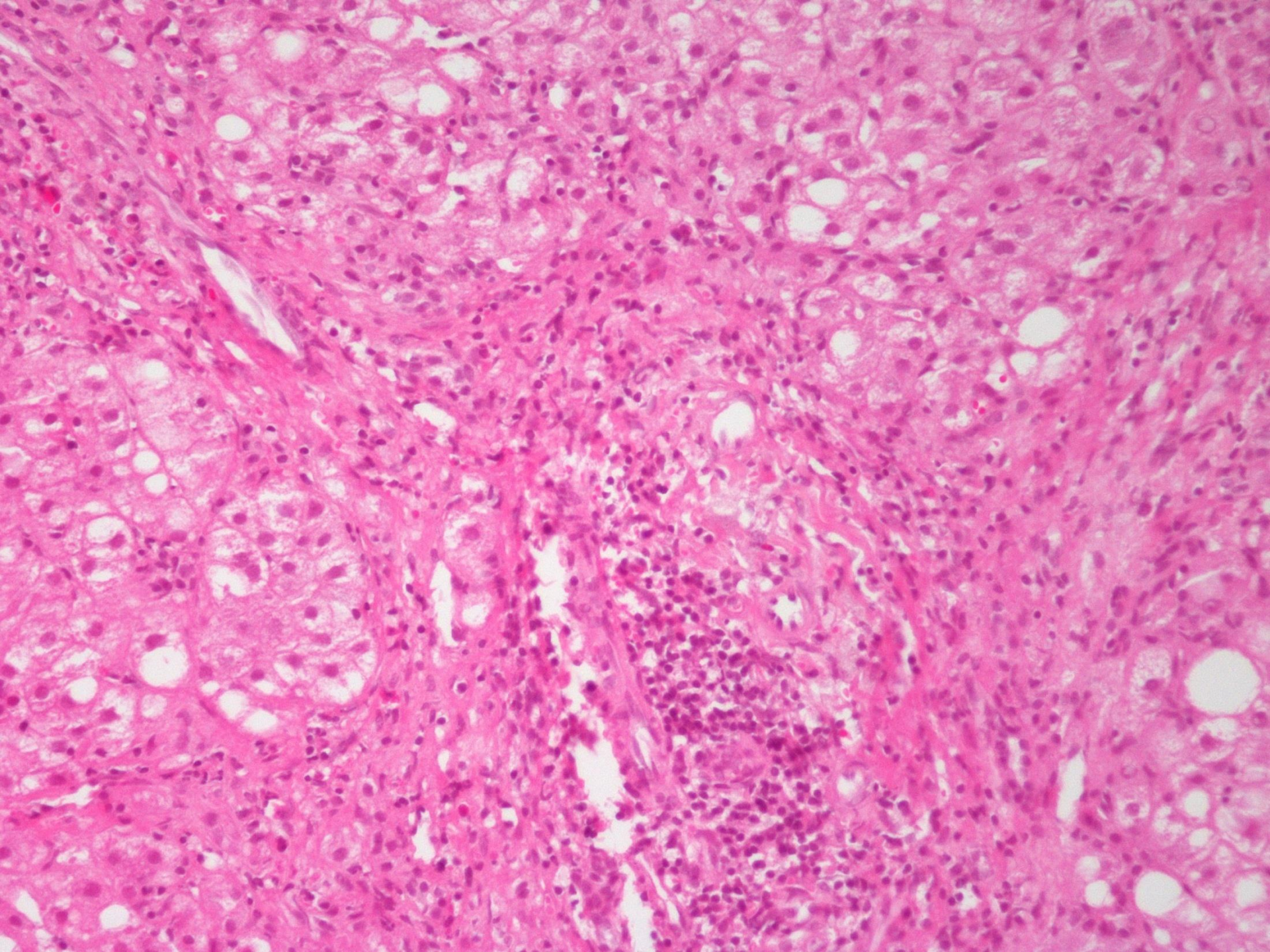

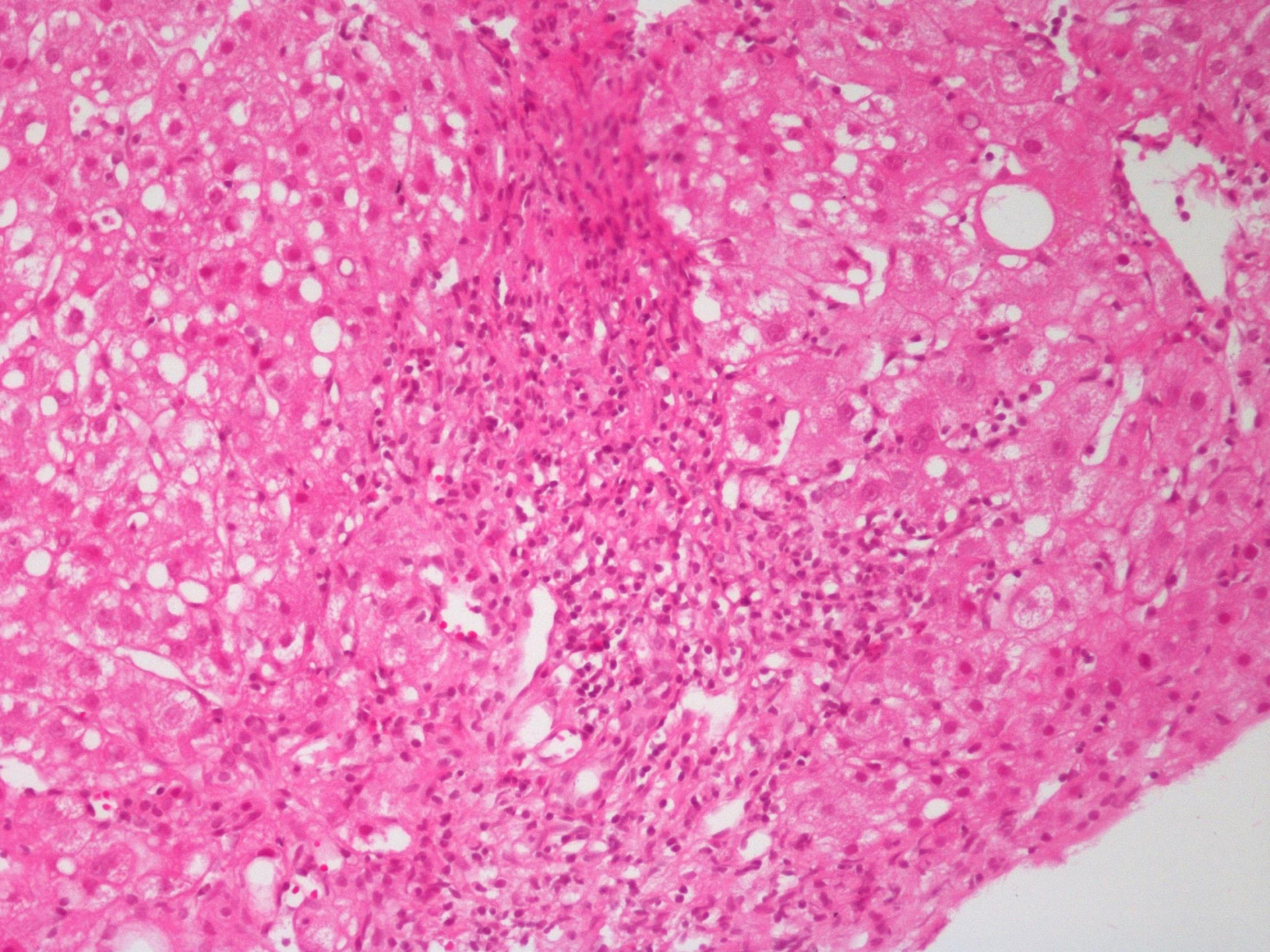

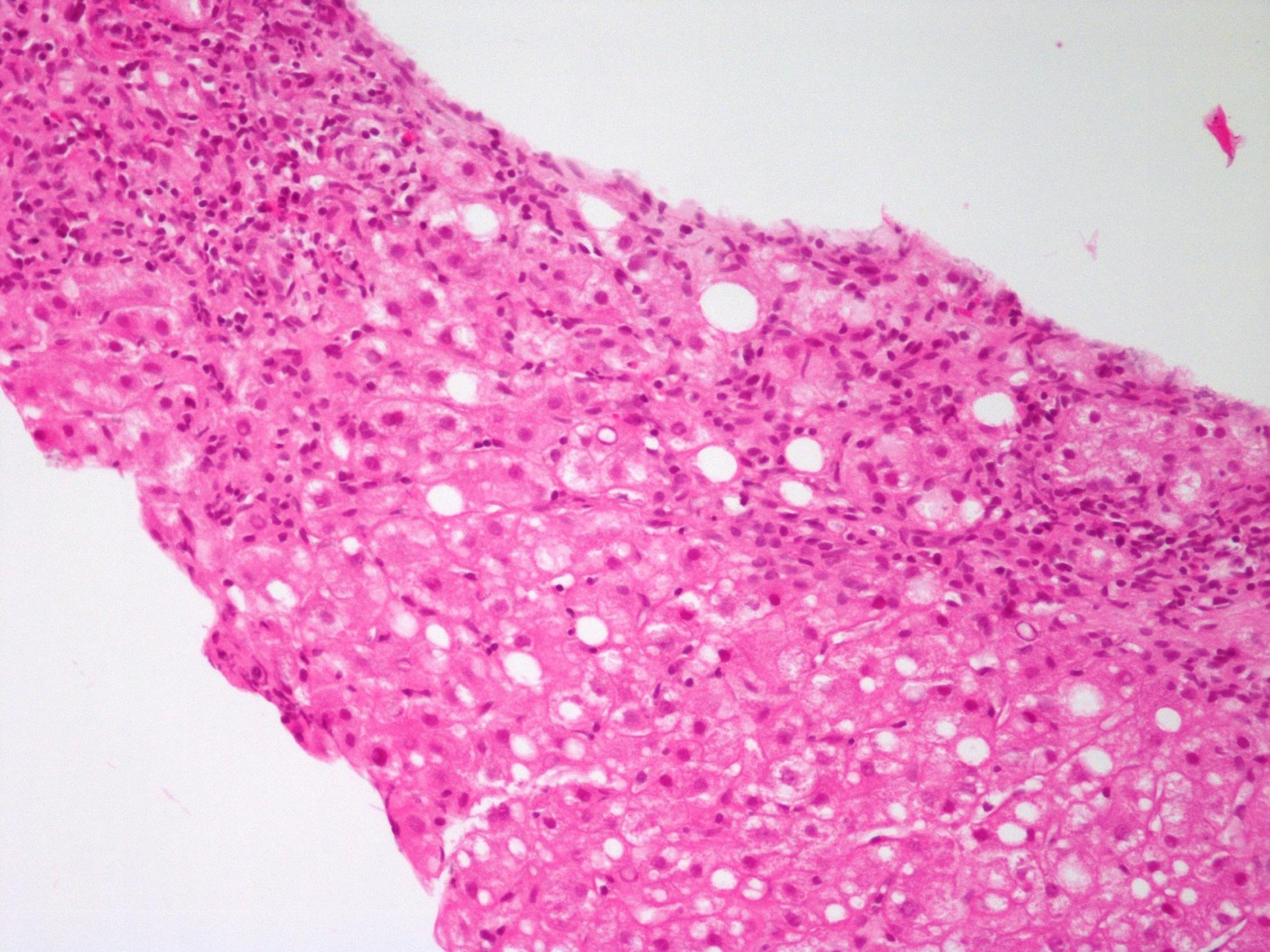

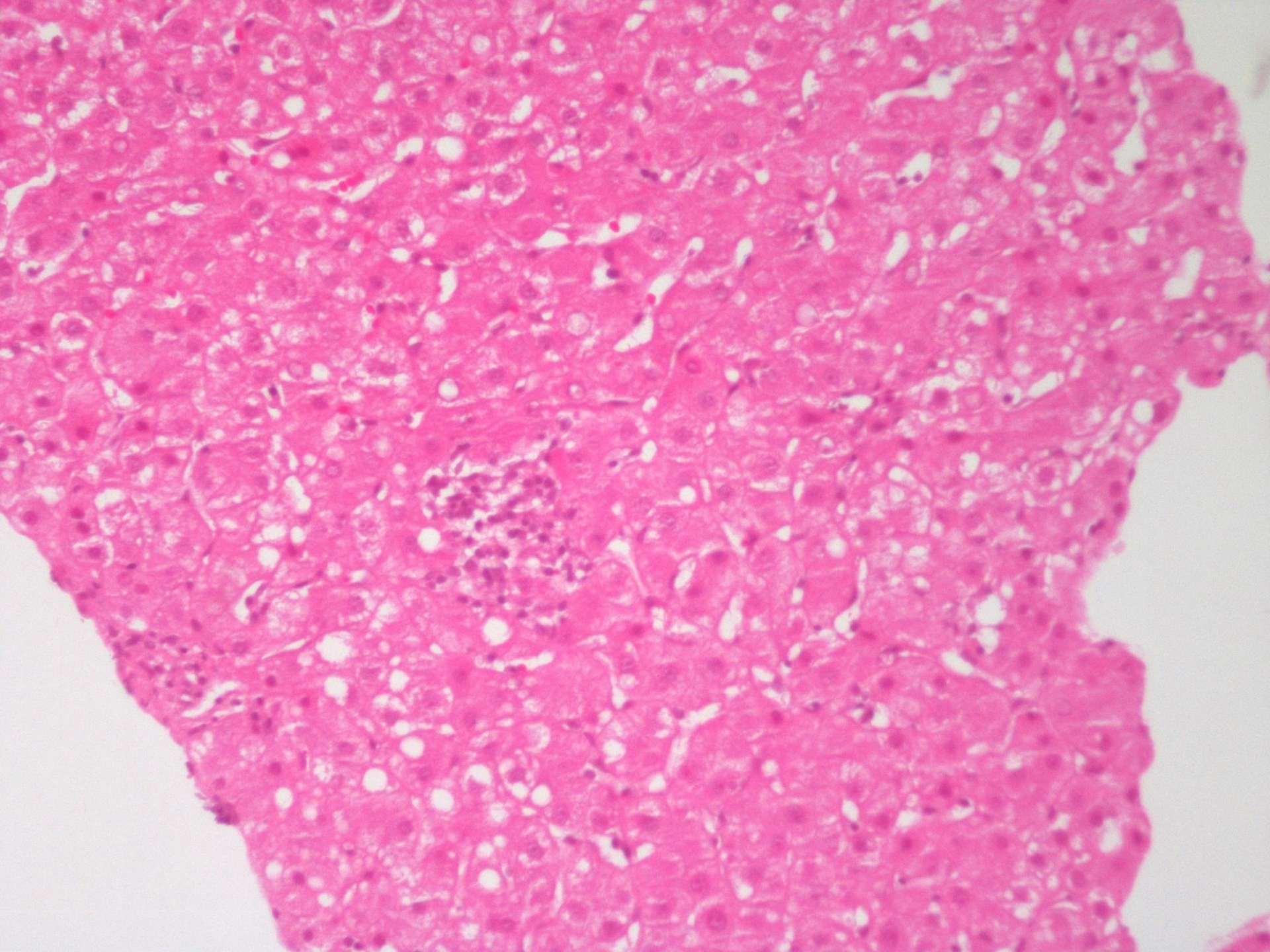

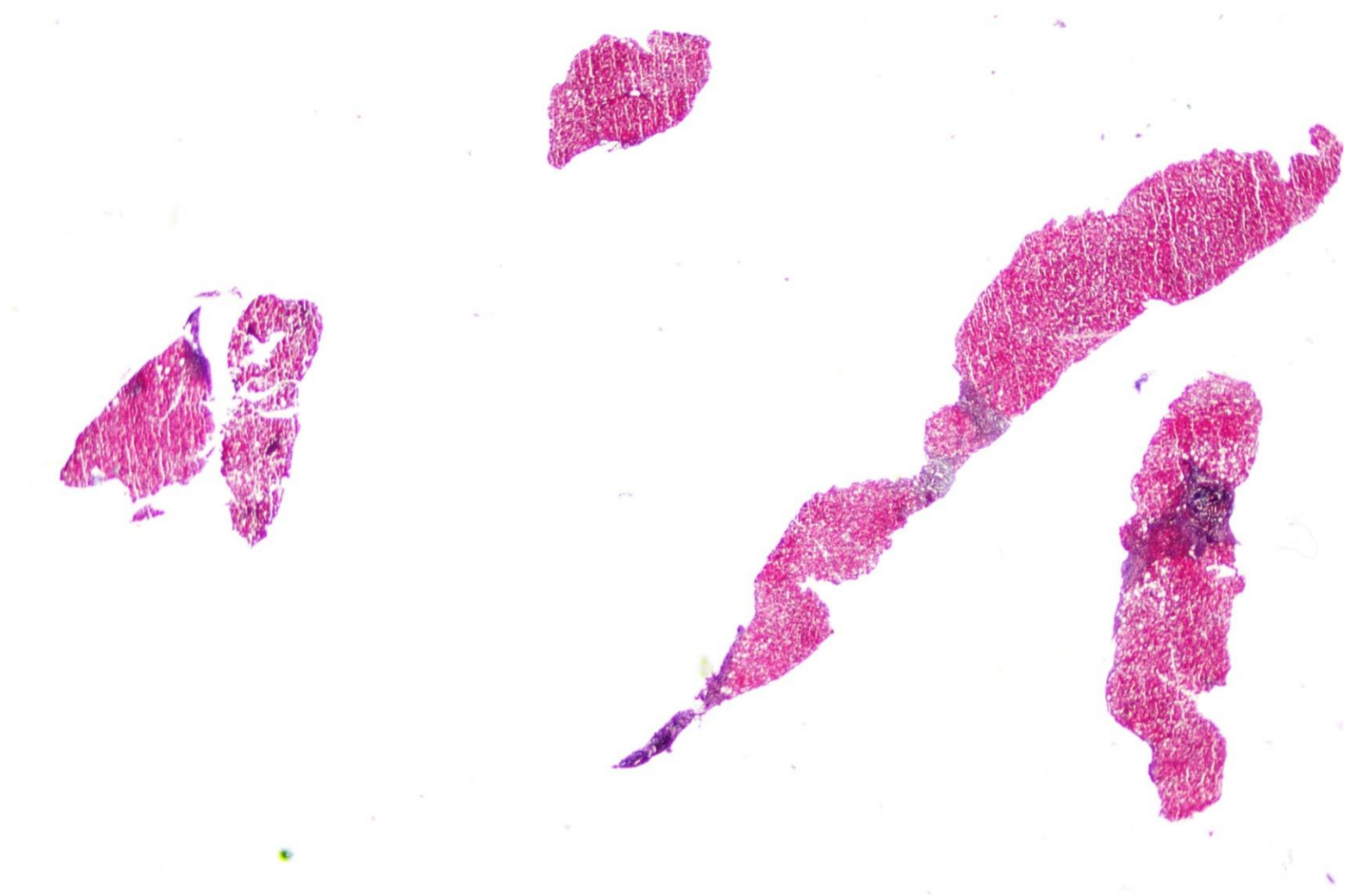

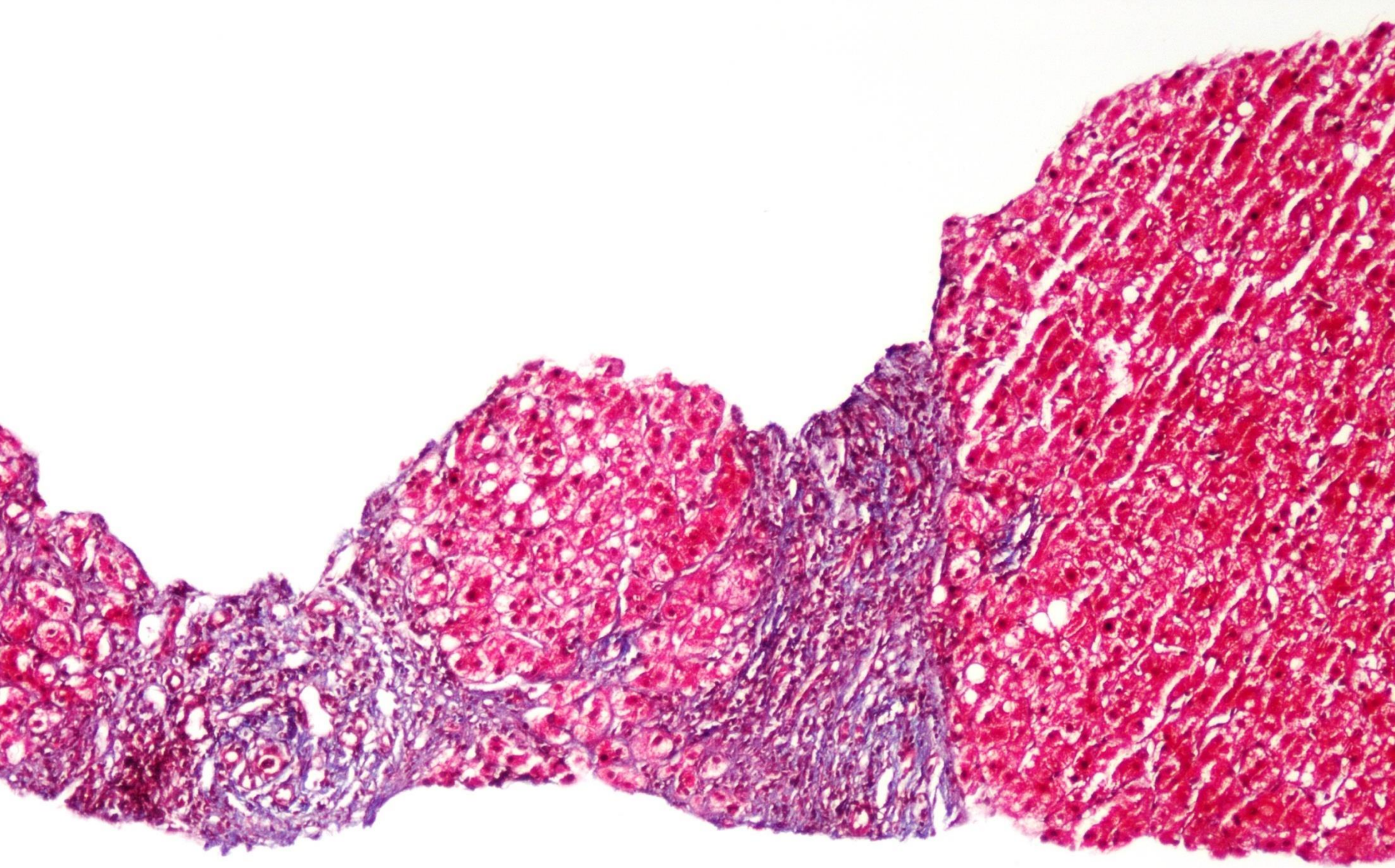

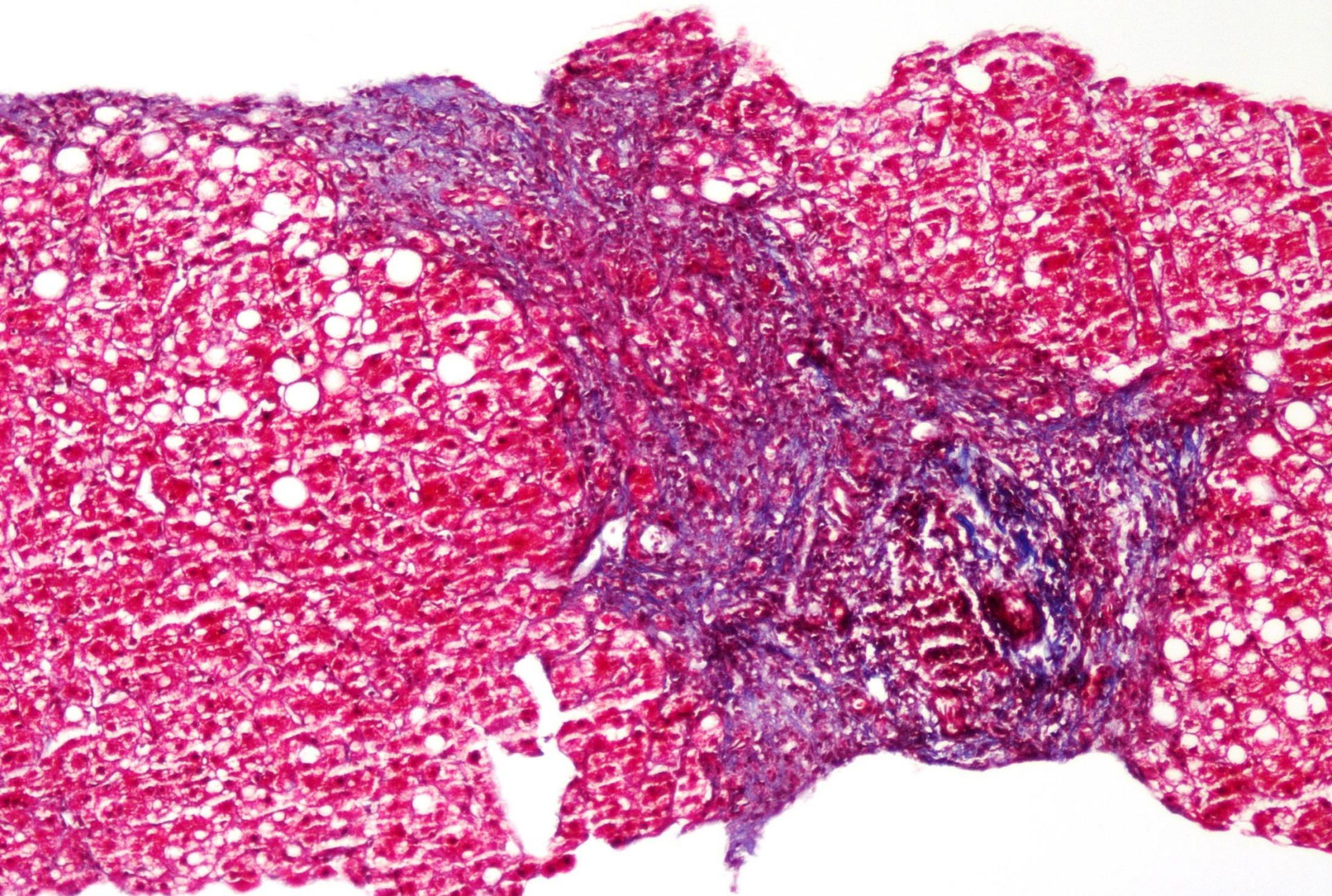

454-12 (ERU)

- **Derece :** Nekroinflamatuvar aktivite **(18)**
 - ⚙ Periportal interface hepatit **(3/4)**
 - ⚙ Geniş nekroz **(0/6)**
 - ⚙ Fokal nekroz **(2/4)**
 - ⚙ Portal inflamasyon **(2/4)**
- **Evre :** Skarlaşma ve yapıda bozulma **(4/6)**

478-15 (ERU)

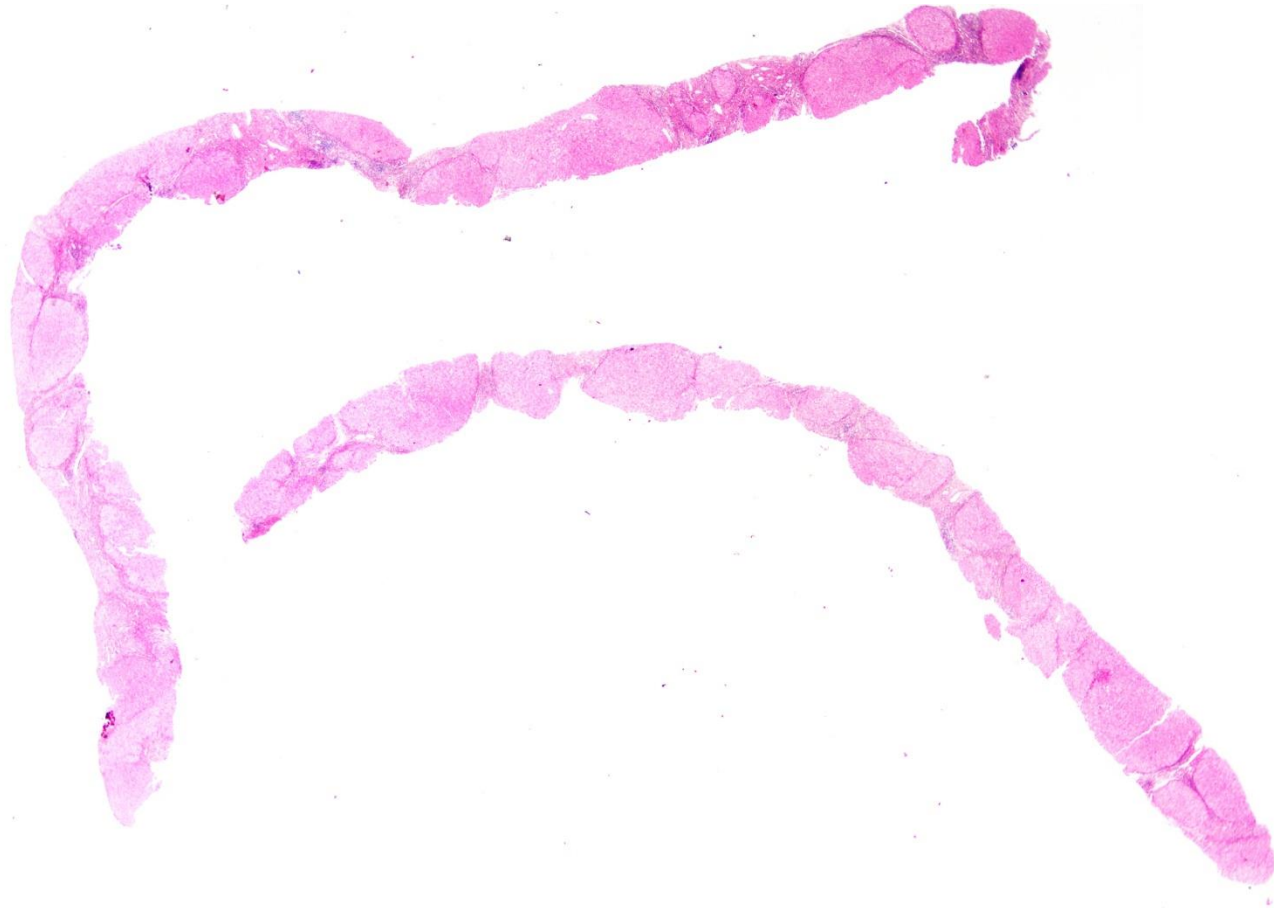

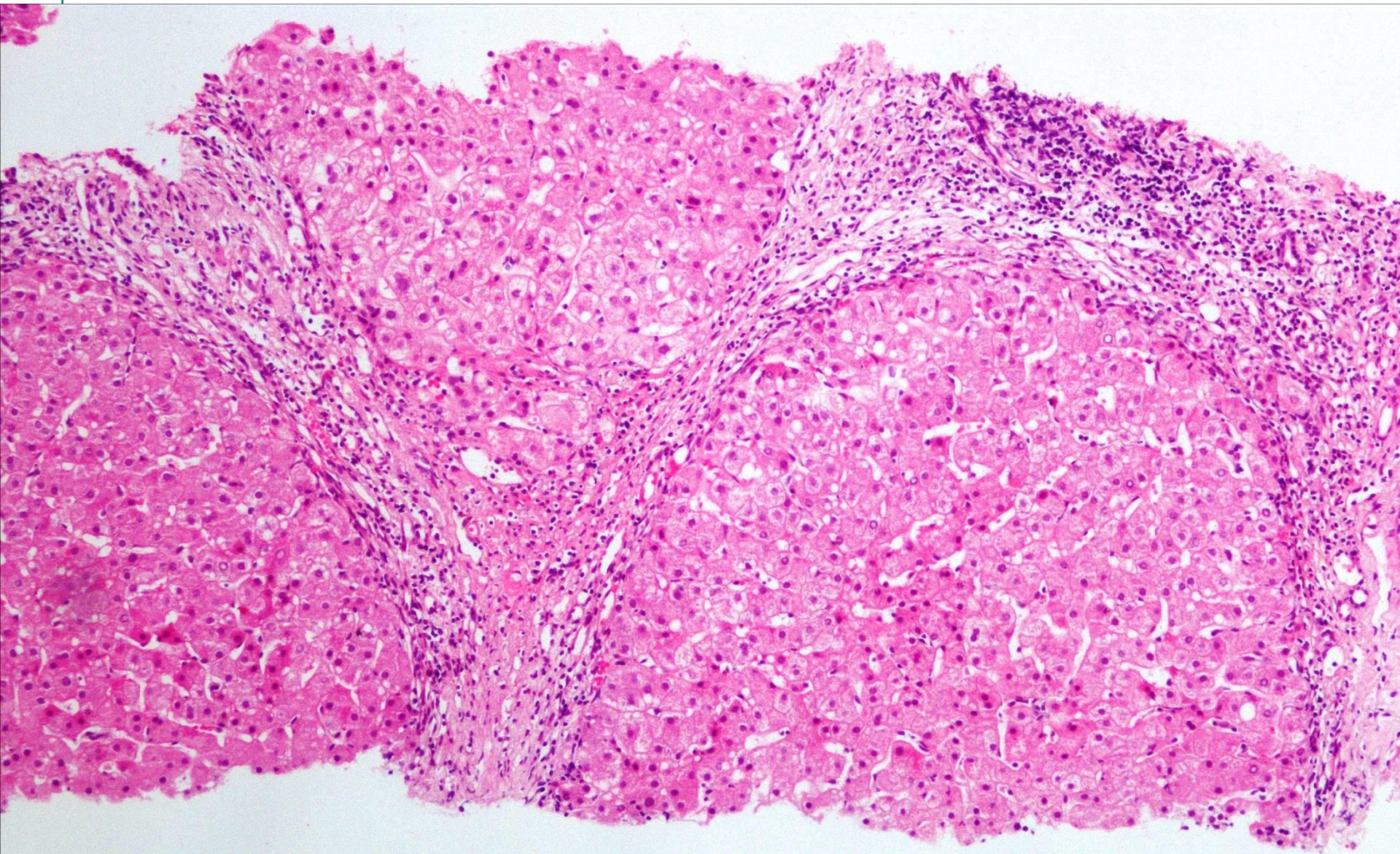

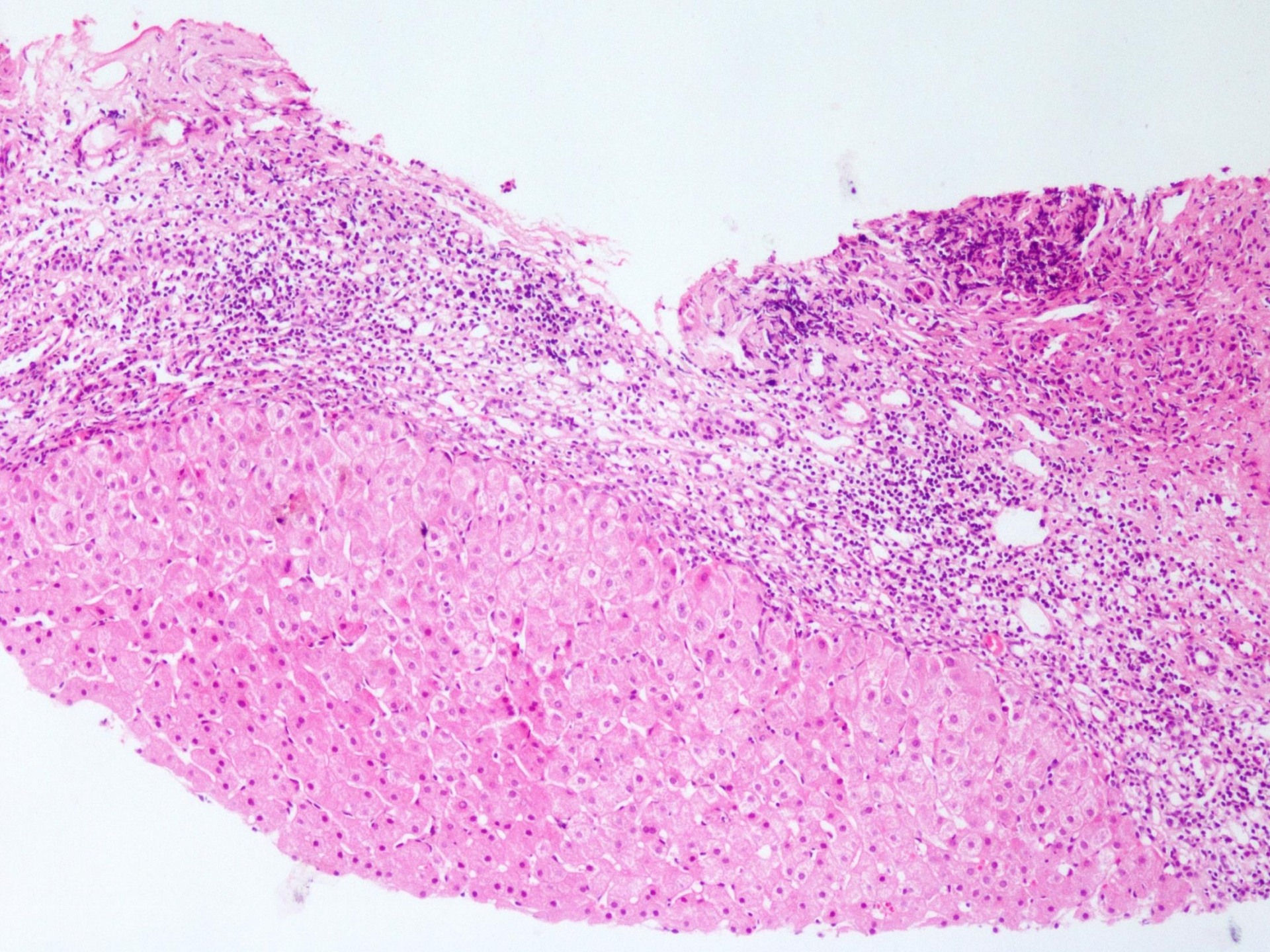

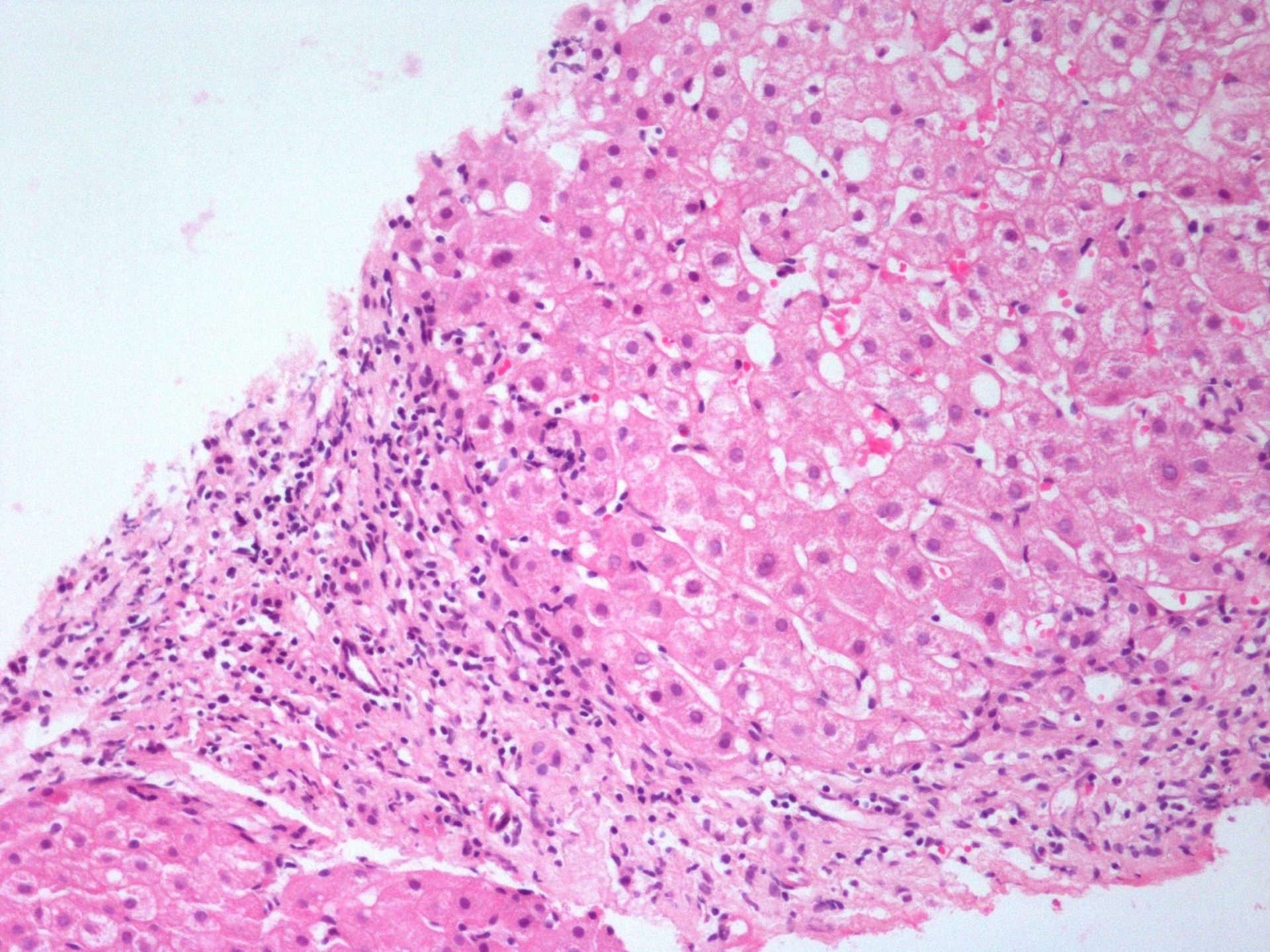

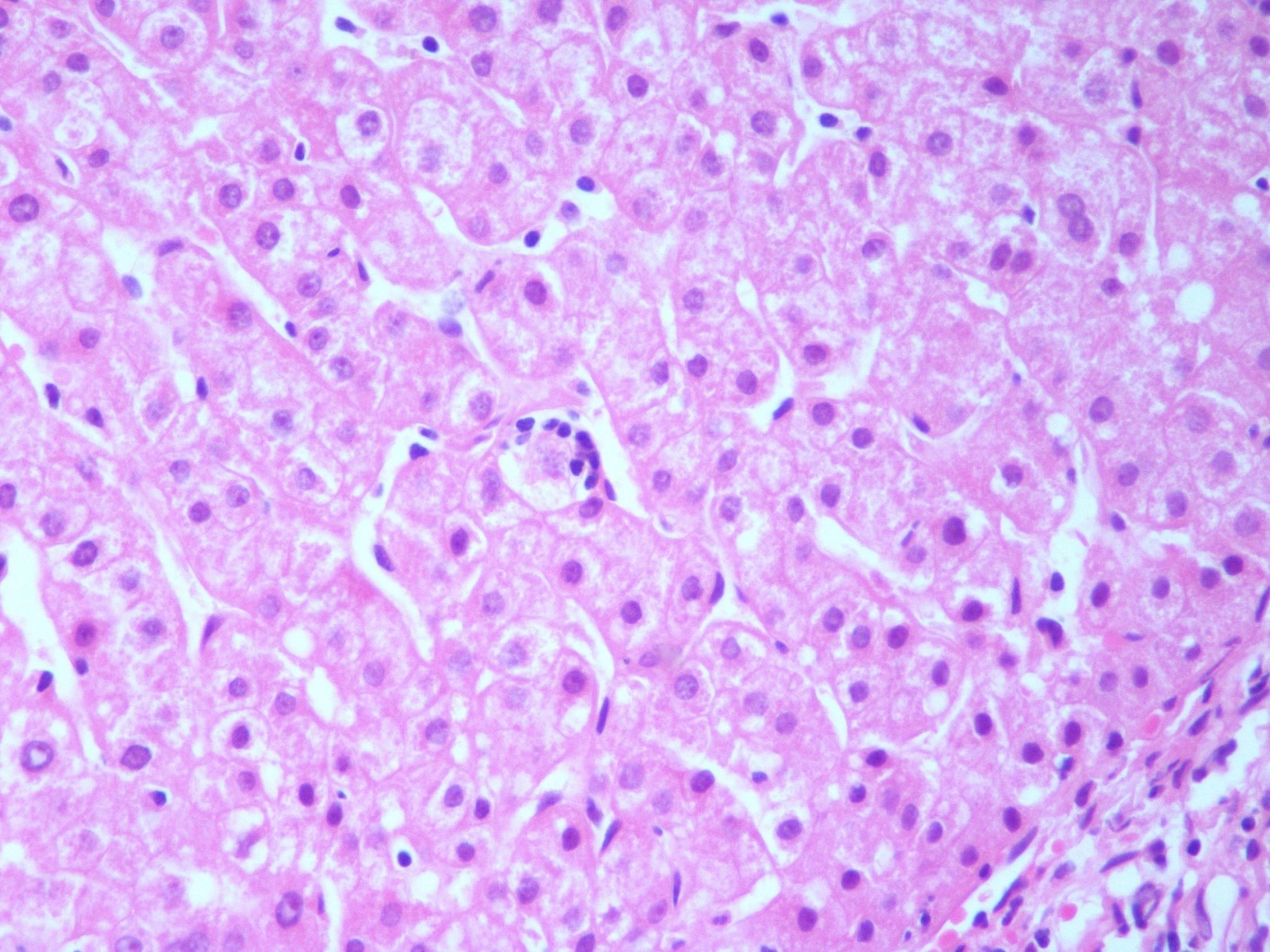

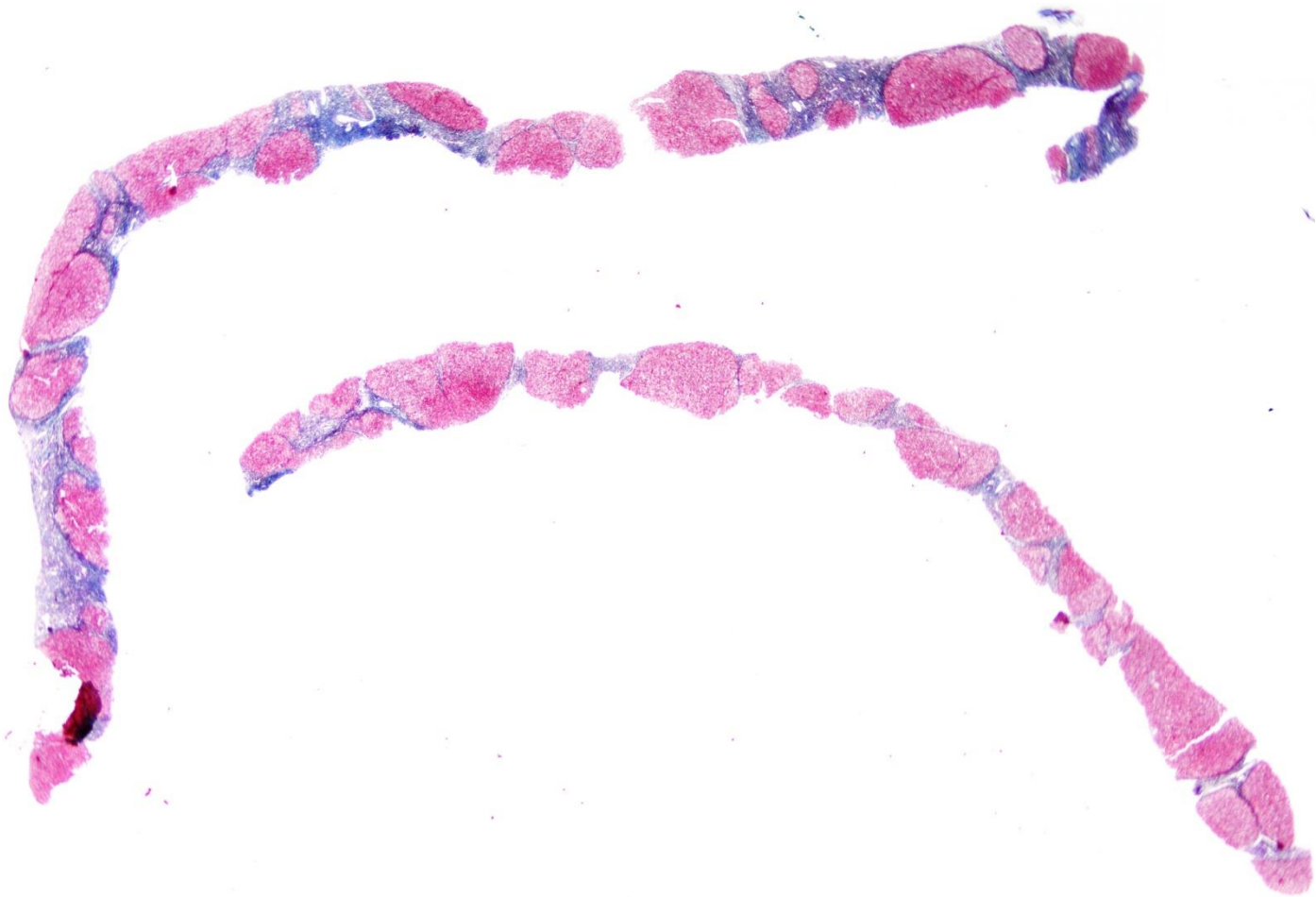

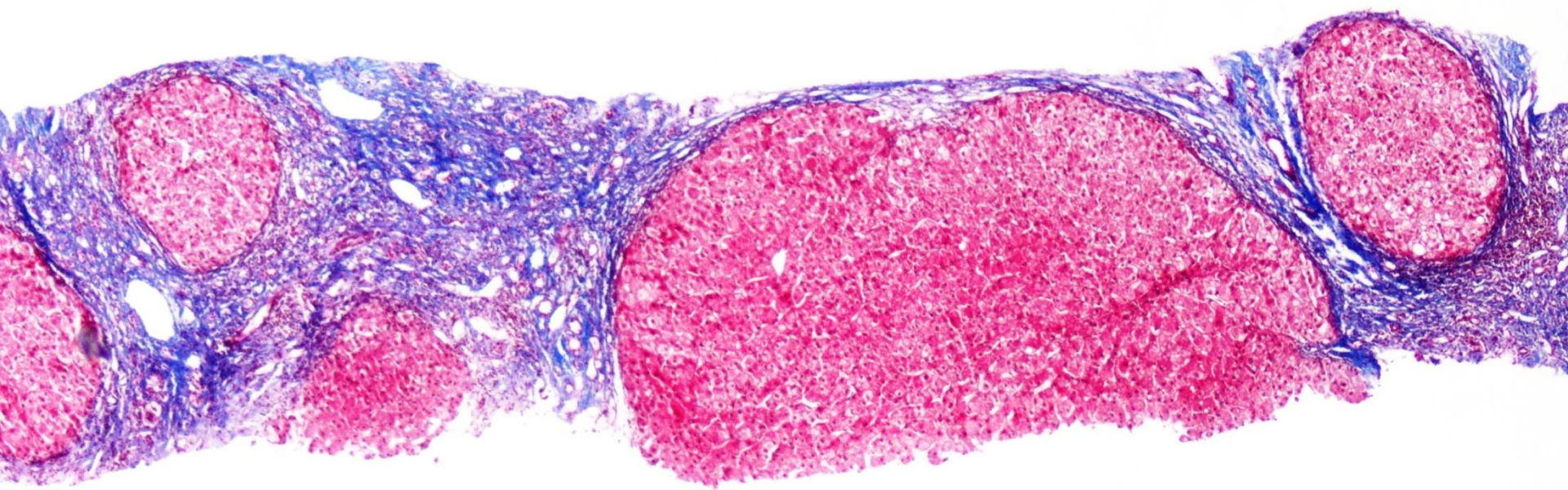

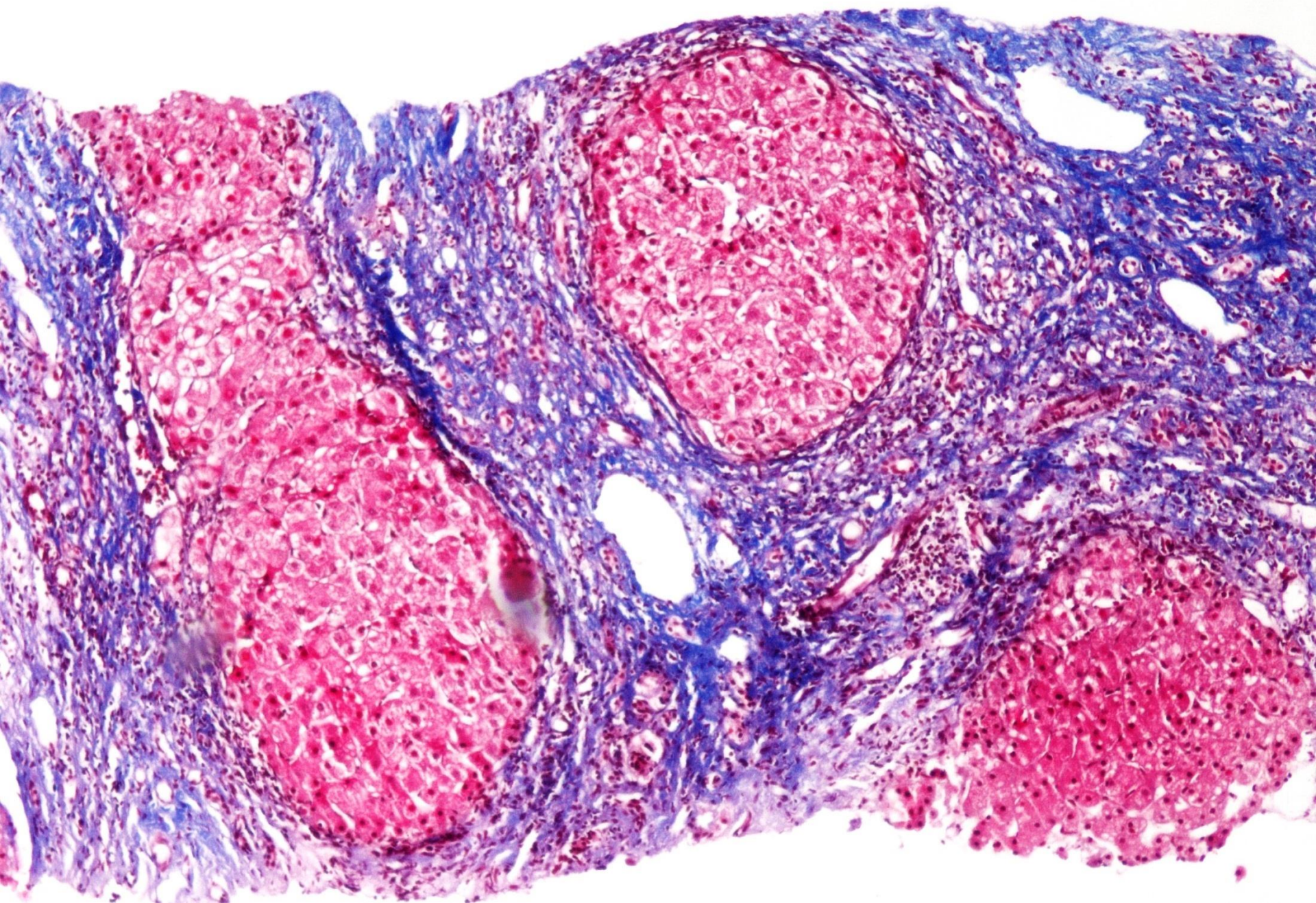

478-15 (ERU)

- **Derece :** Nekroinflamatuvar aktivite **(5/18)**
 - ⚙ Periportal interface hepatit **(2)**
 - ⚙ Geniş nekroz **(0)**
 - ⚙ Fokal nekroz **(1)**
 - ⚙ Portal inflamasyon **(2)**
- **Evre:** Skarlaşma ve yapıda bozulma **(6/6)**